

Treatment of Osteoporotic Fx

Dr.Mehdi Komijani

Orthopedic Surgeon

Fellowship of Hip and Pelvis Surgery

72 y/o male

Back pain

W/o trauma







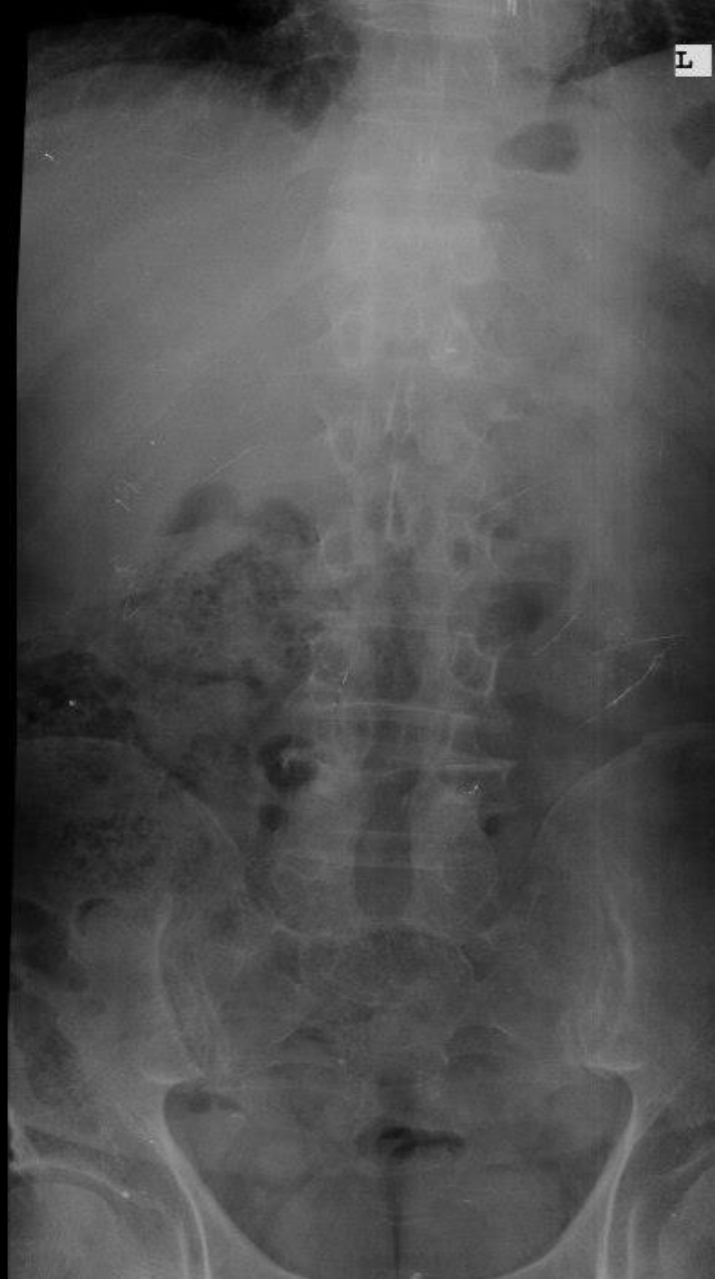

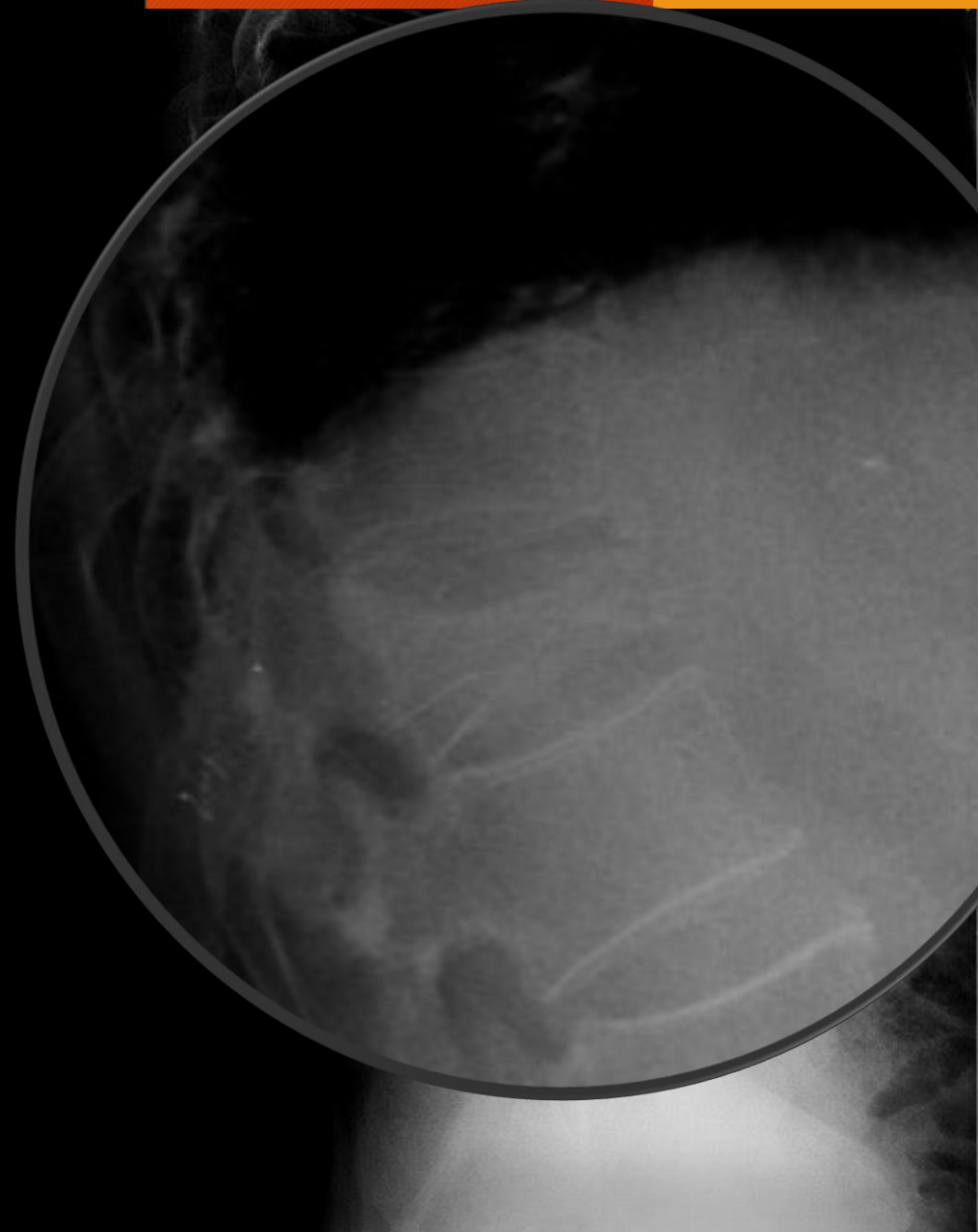

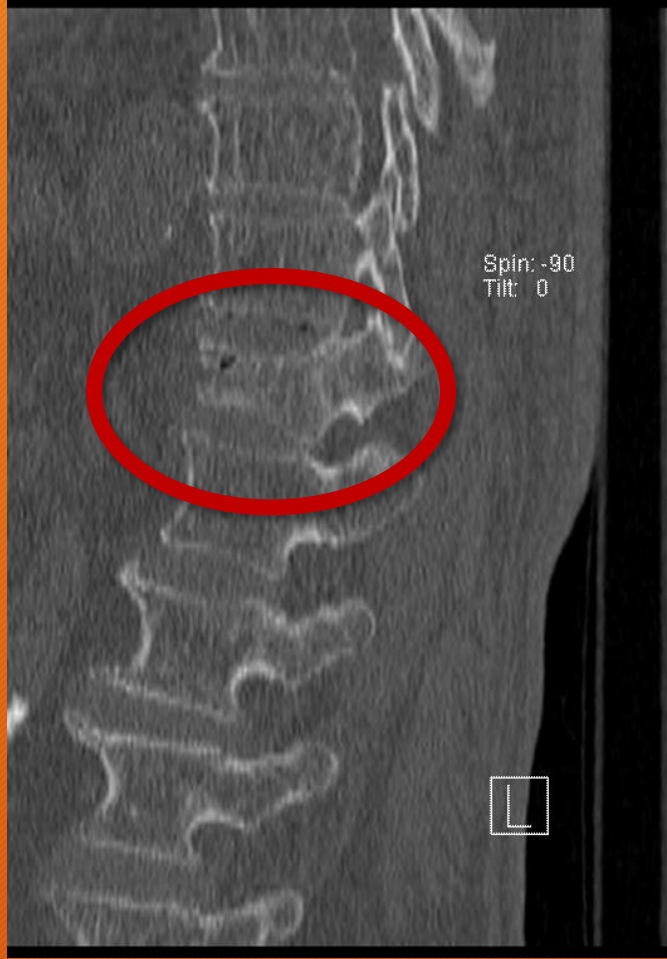

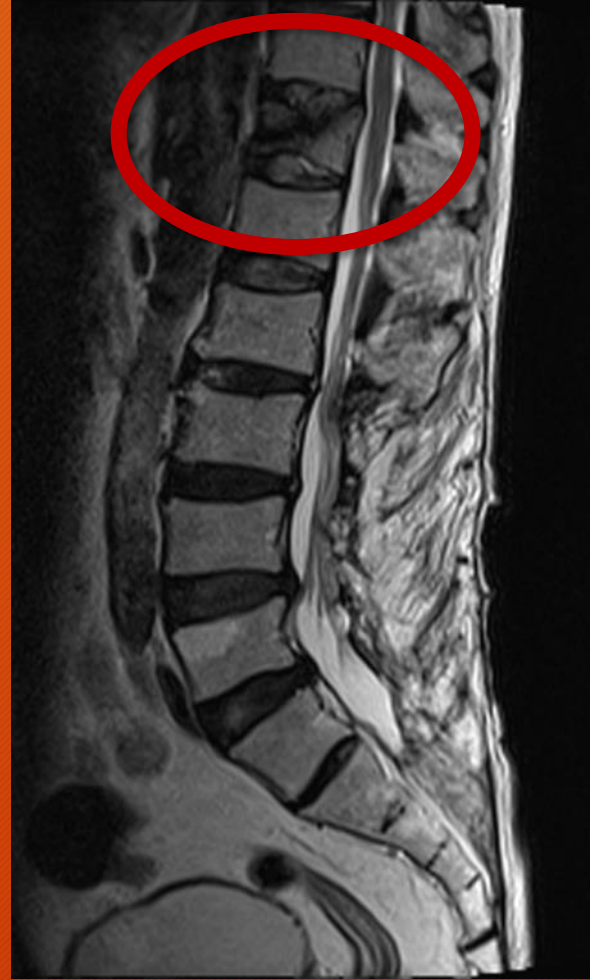

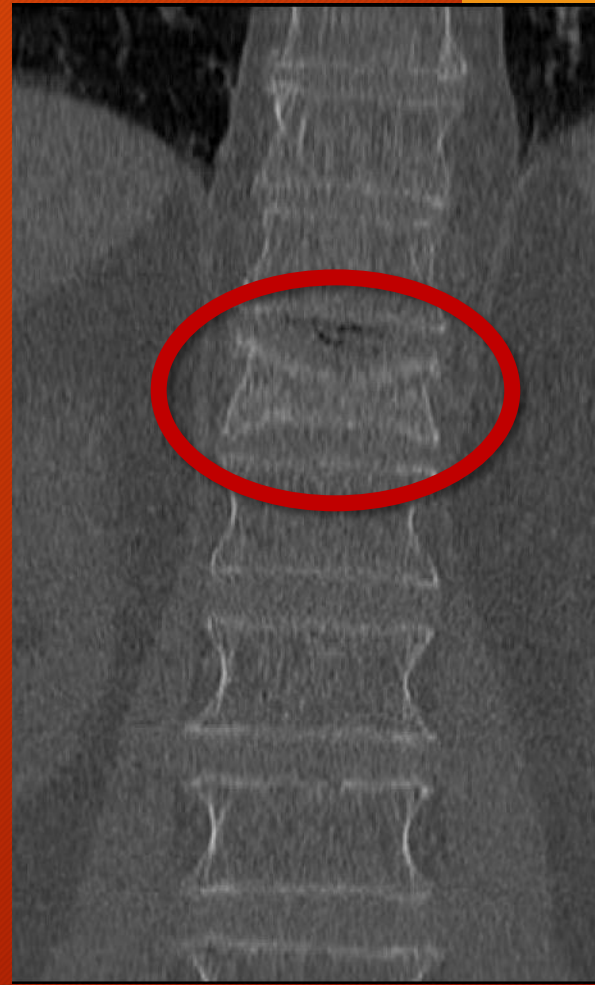

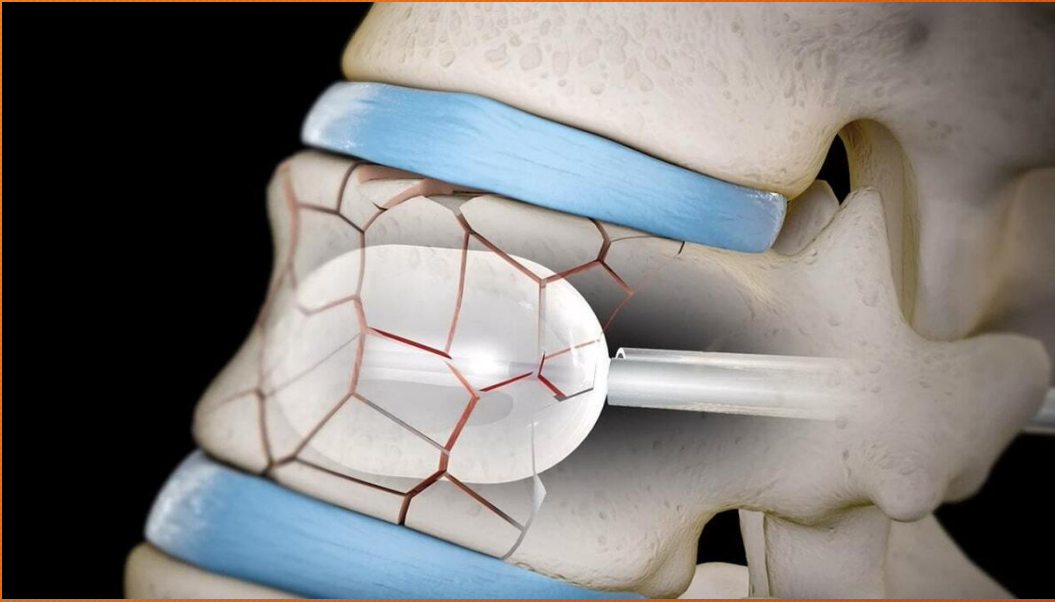

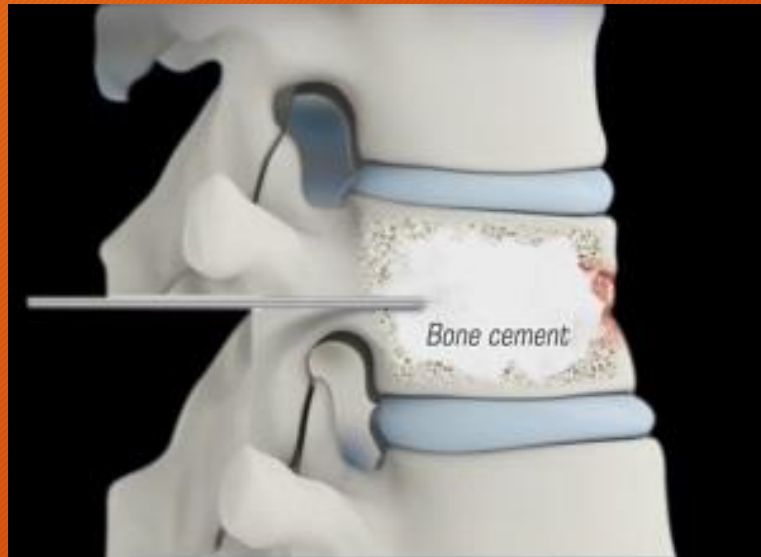

Vertebroplasty / Kyphoplasty



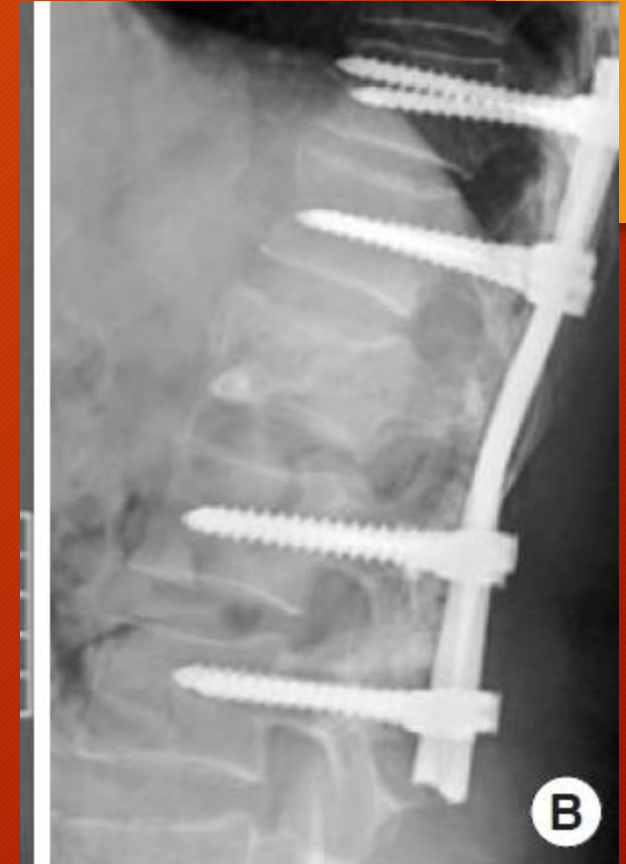

Instrumentation



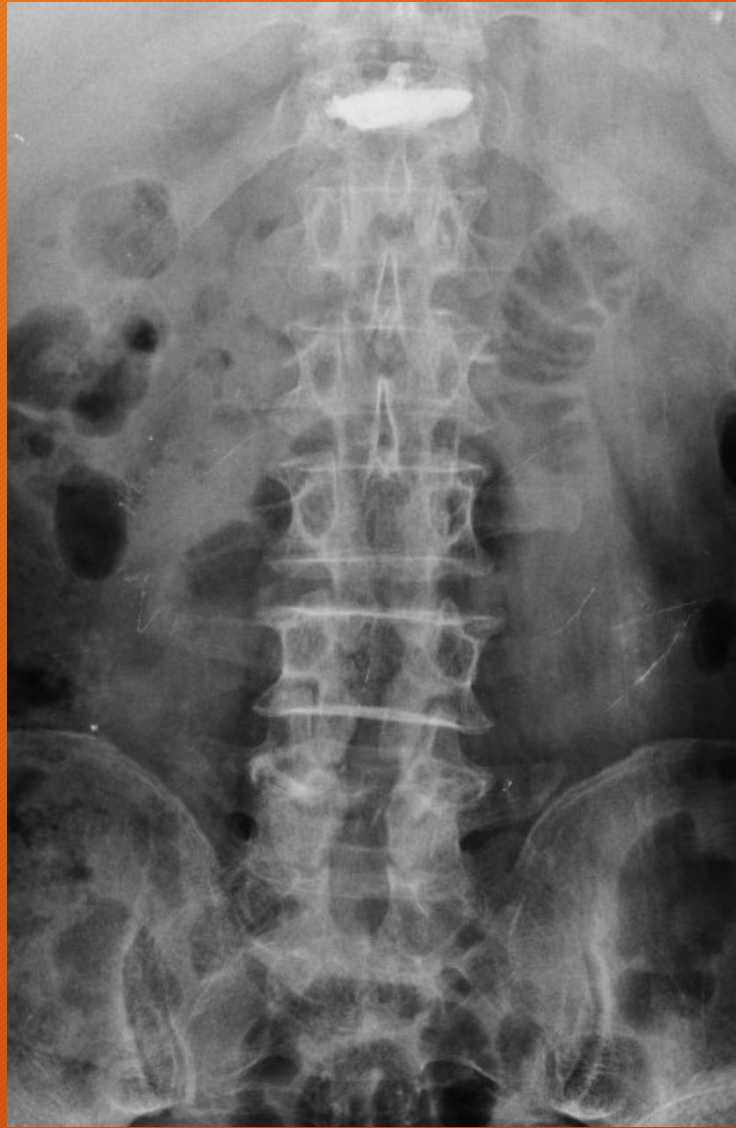

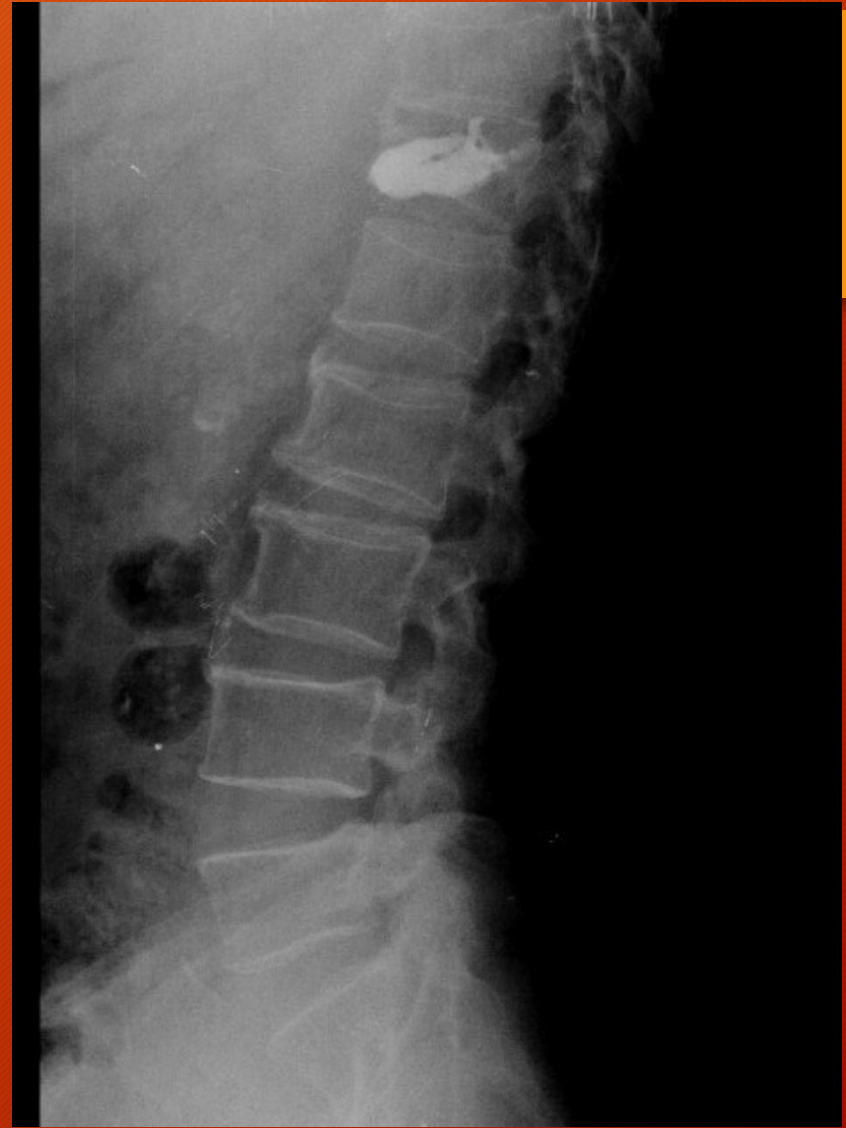

83 y/o woman

Rt hip pain

Simple falling

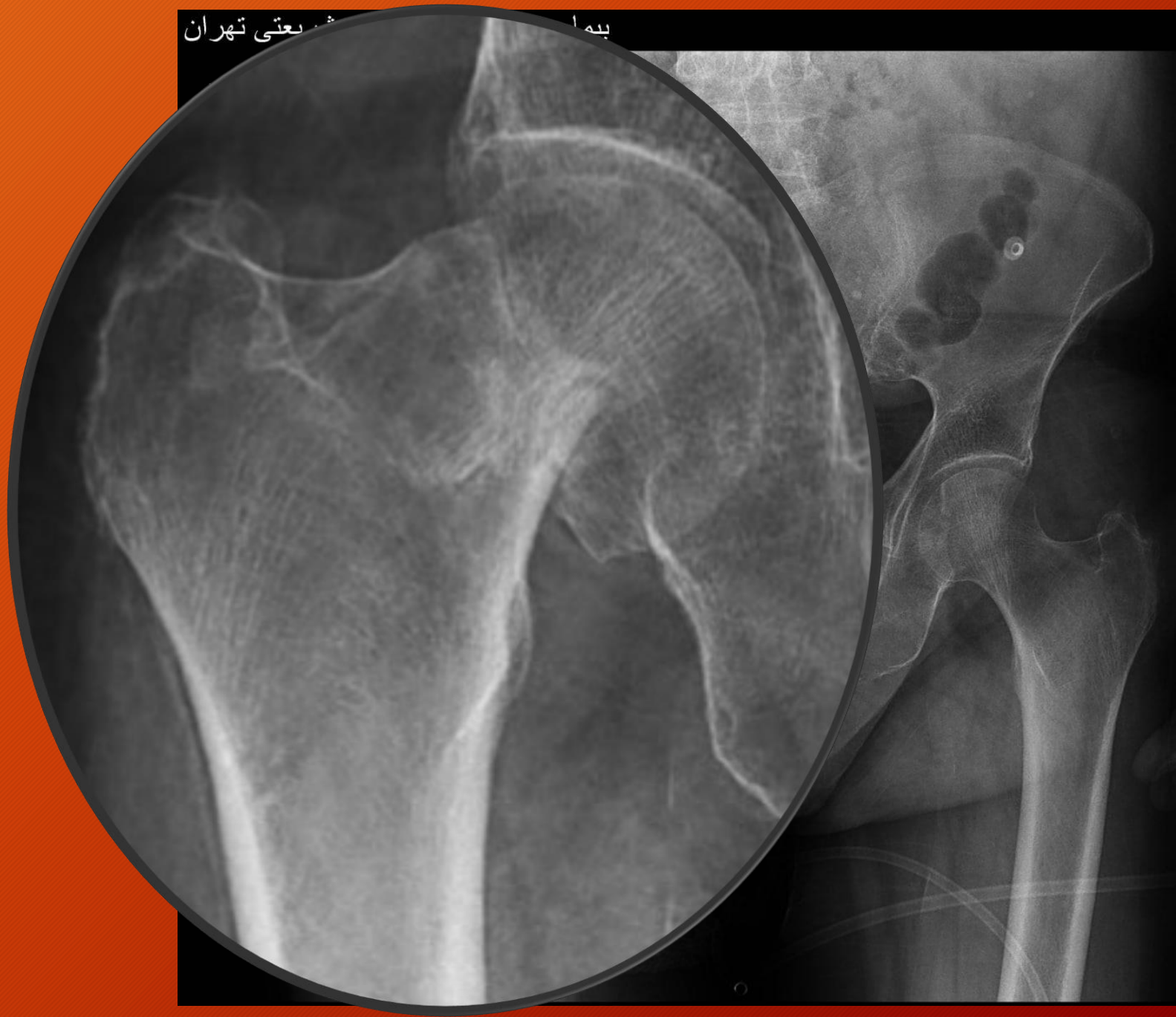

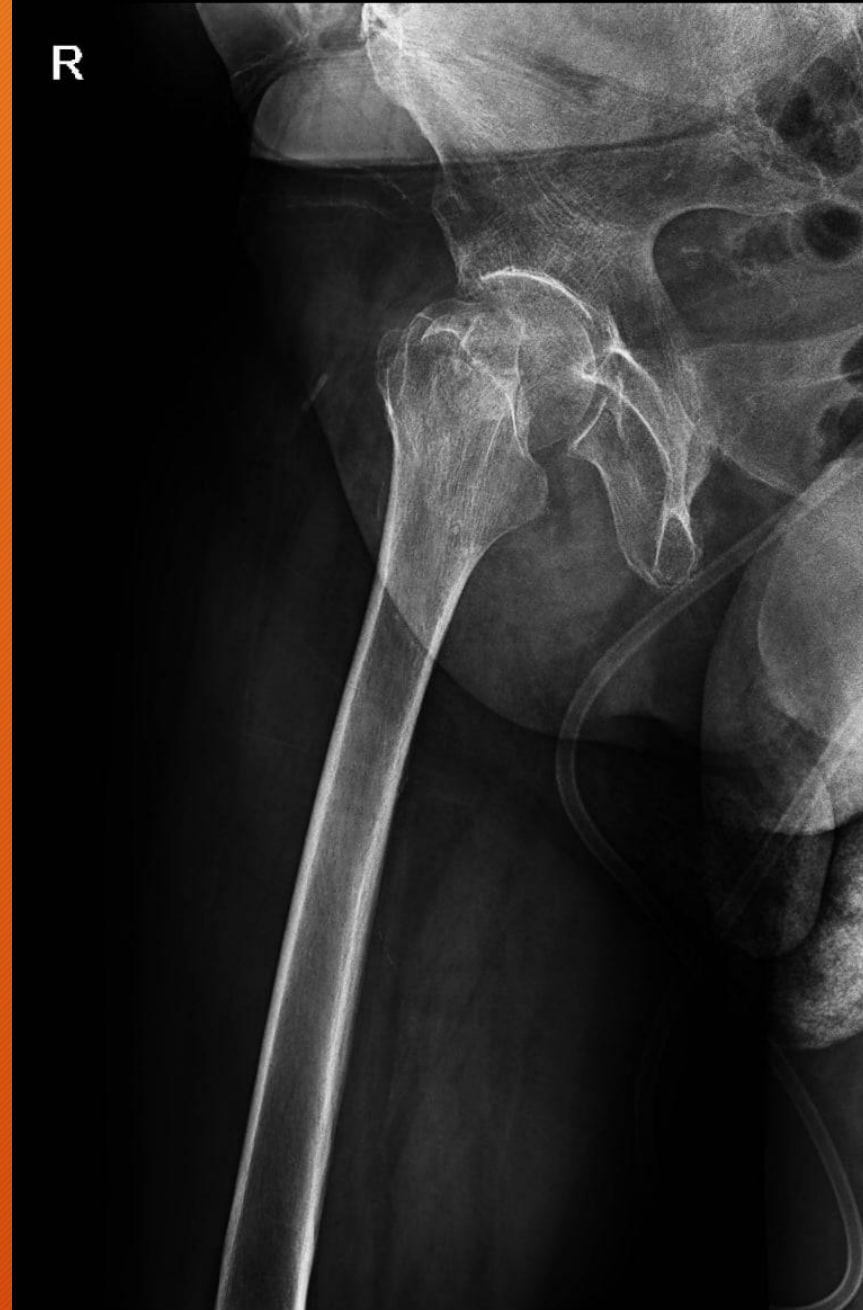

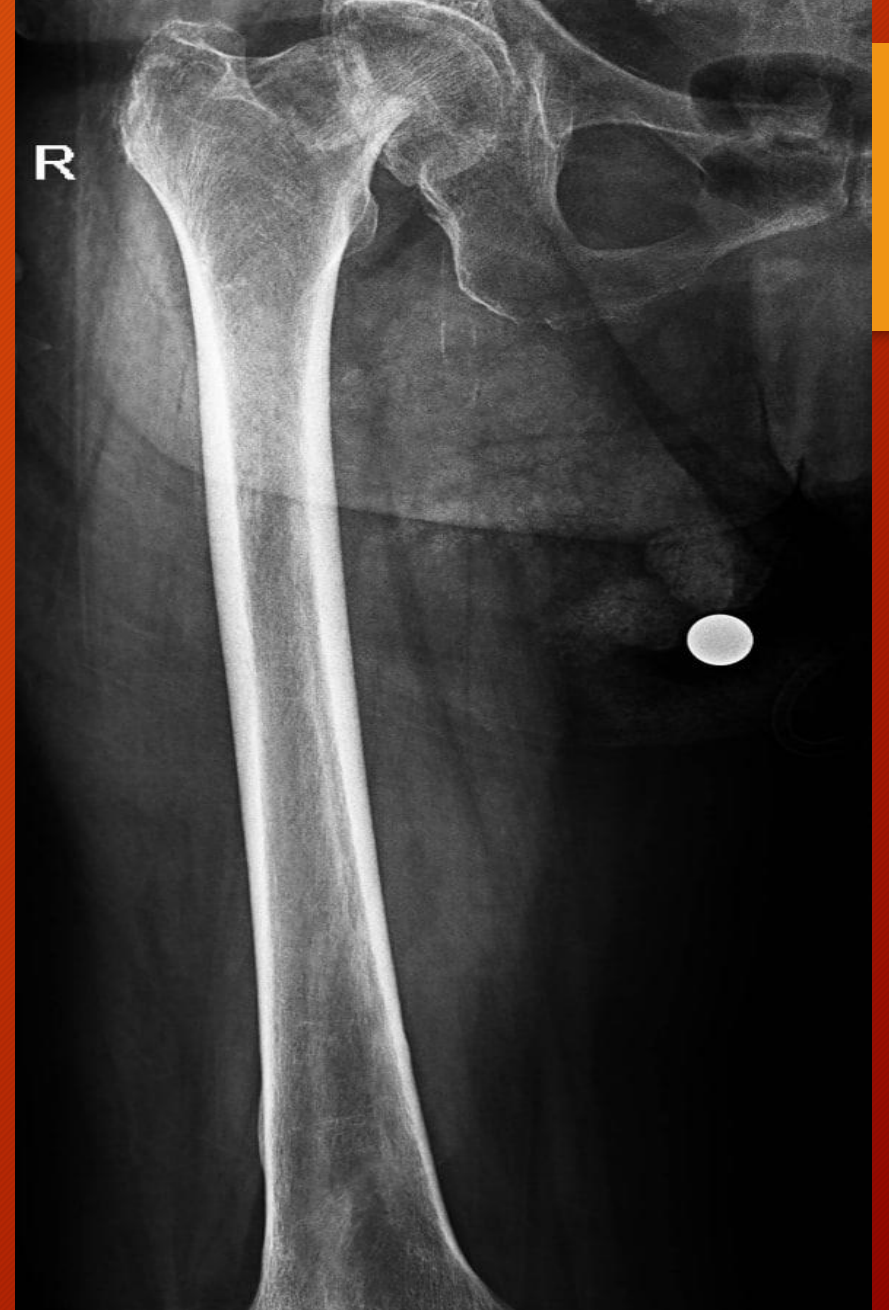

Cemented stem

Cementless stem



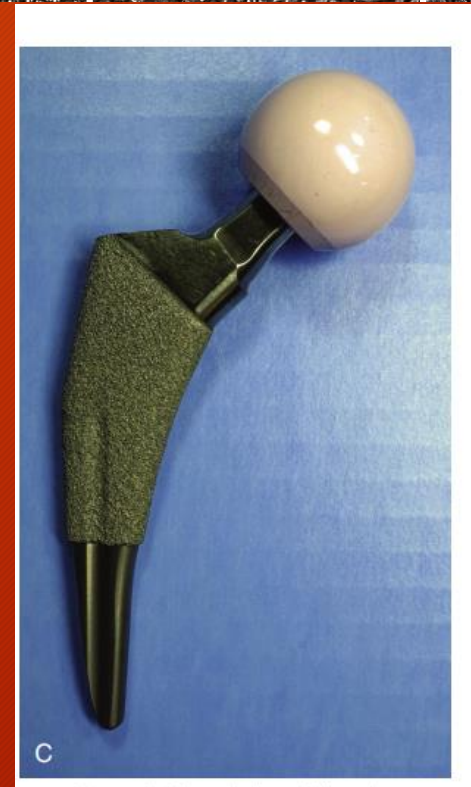

R





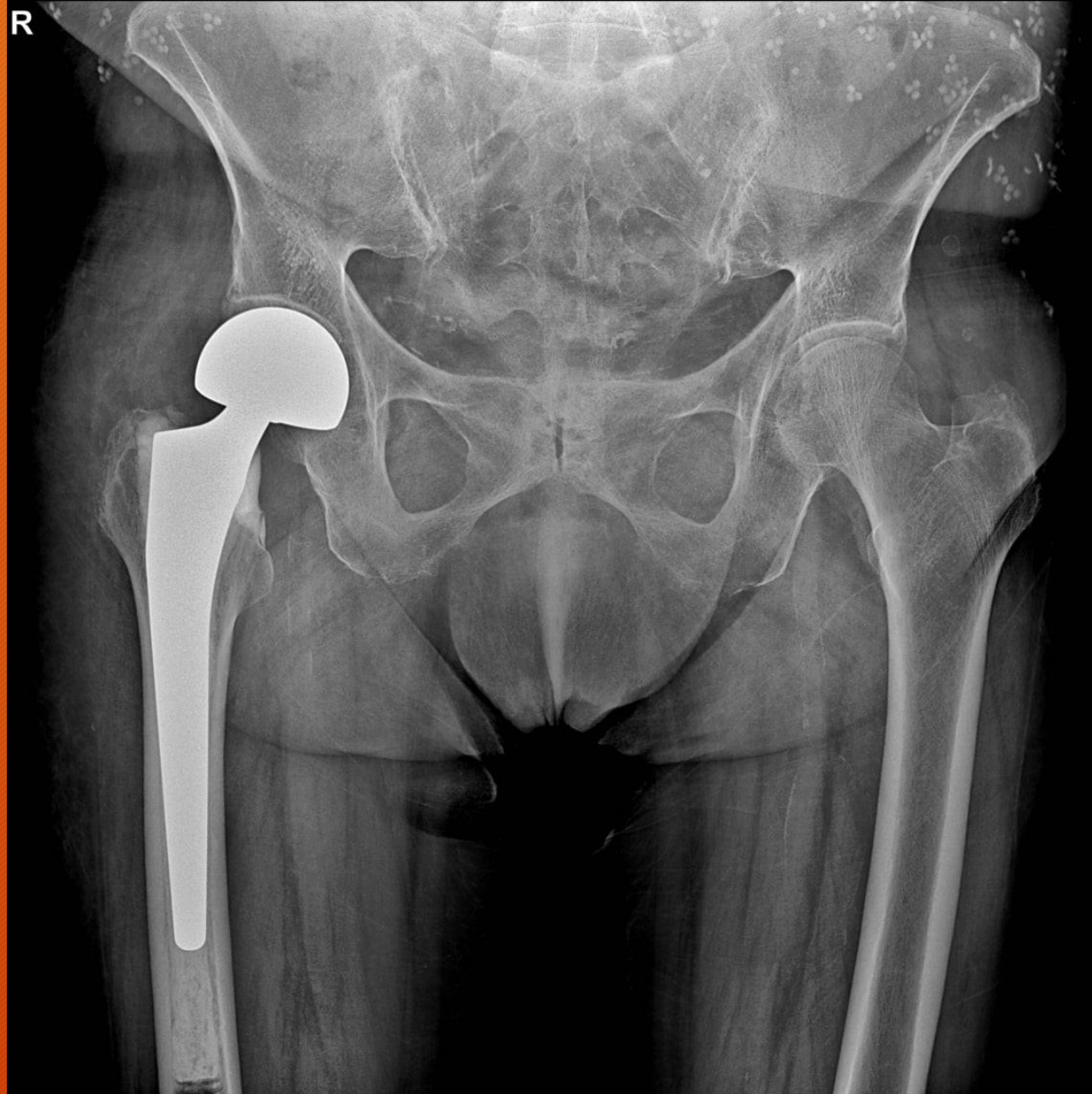

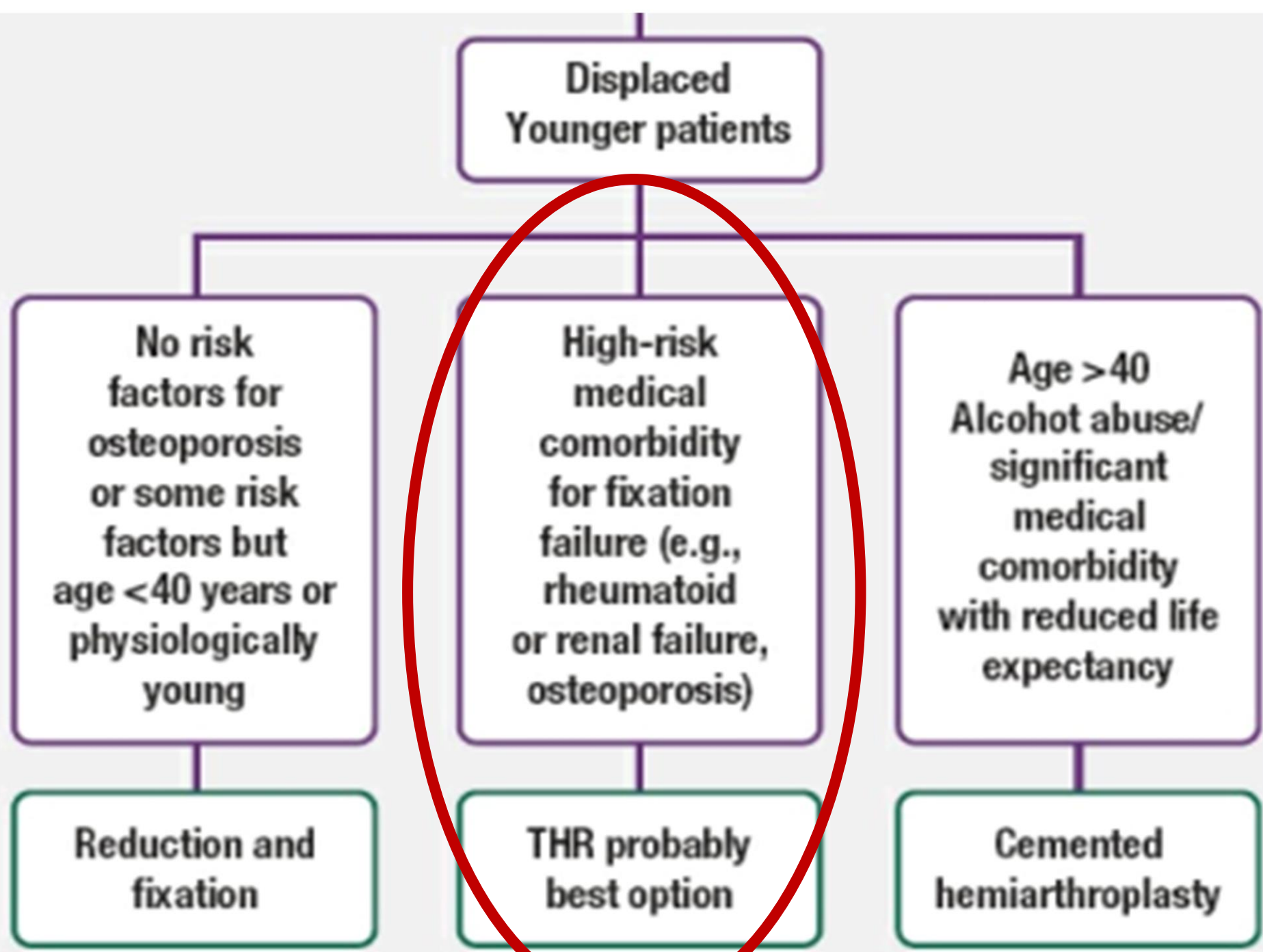

6 years ago

37 y/o female

ESRD

Lt hip pain without trauma



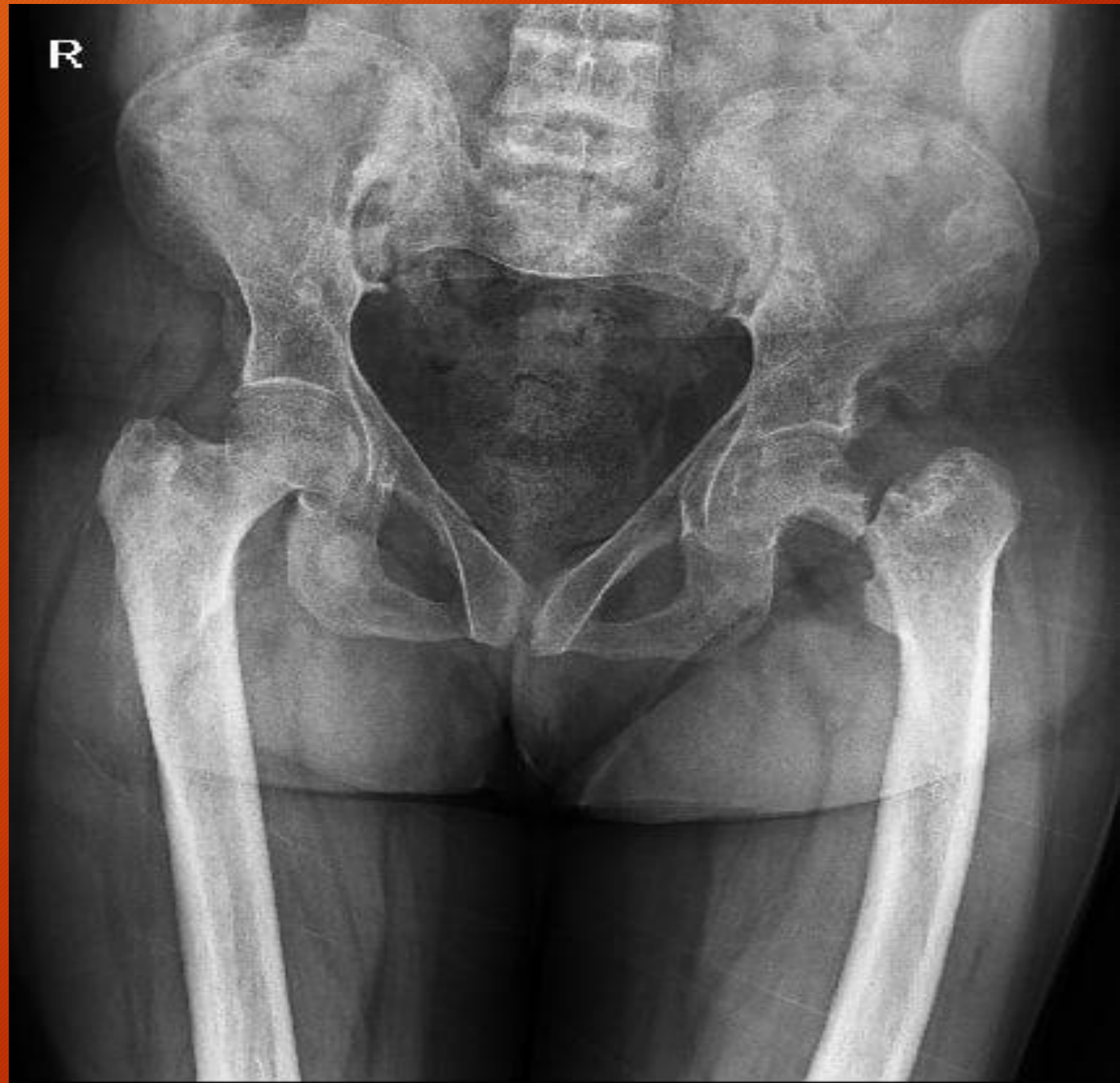

Lt THA



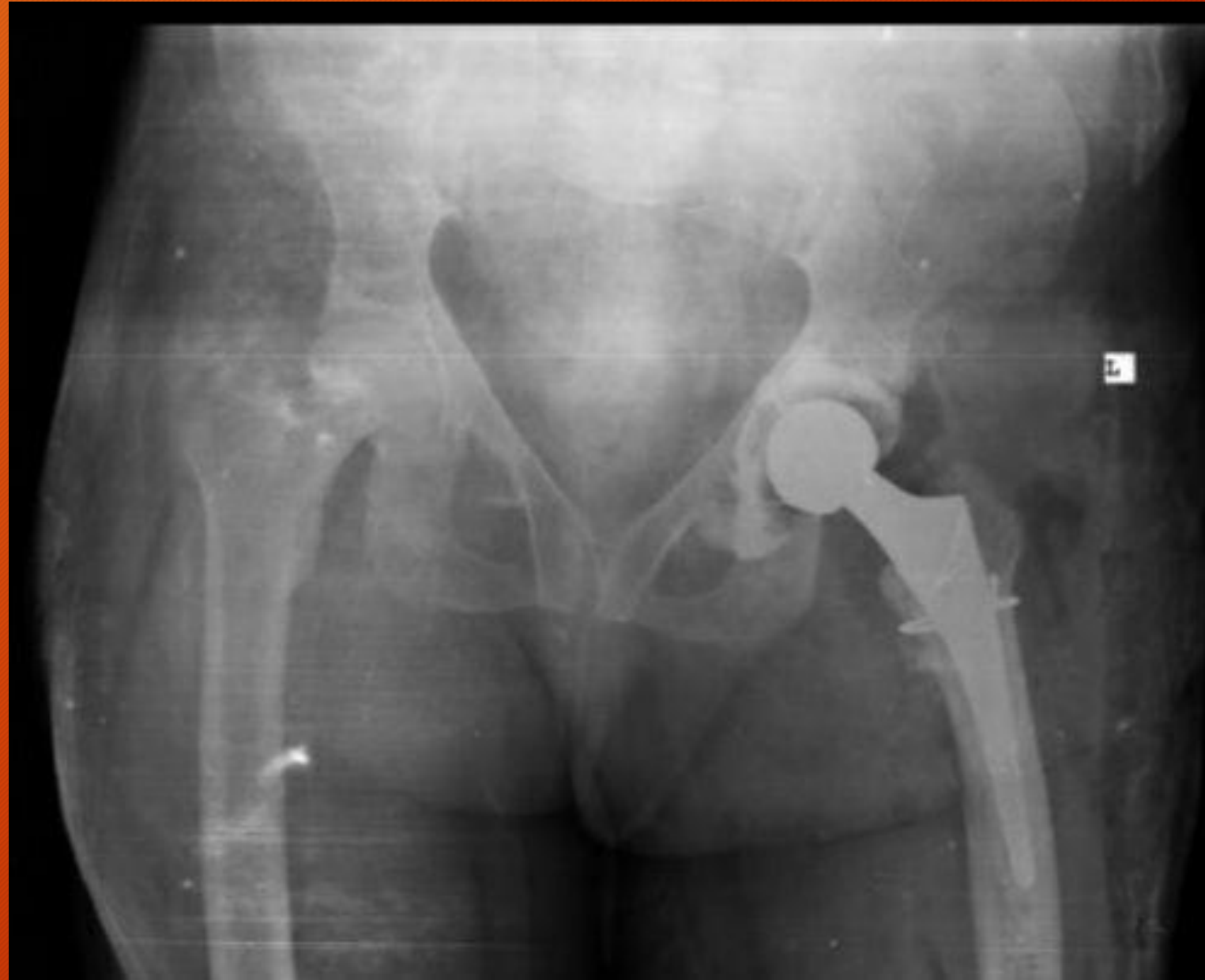

After 2 years

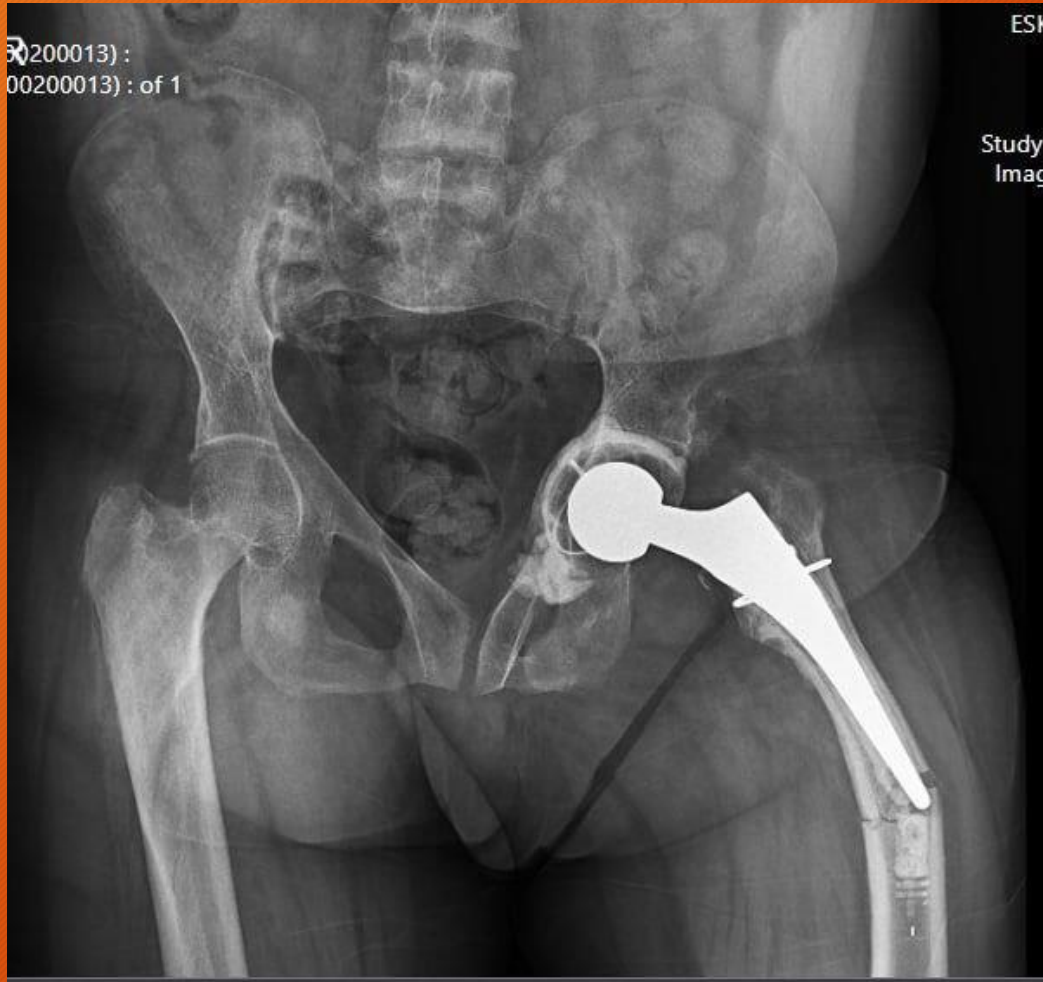

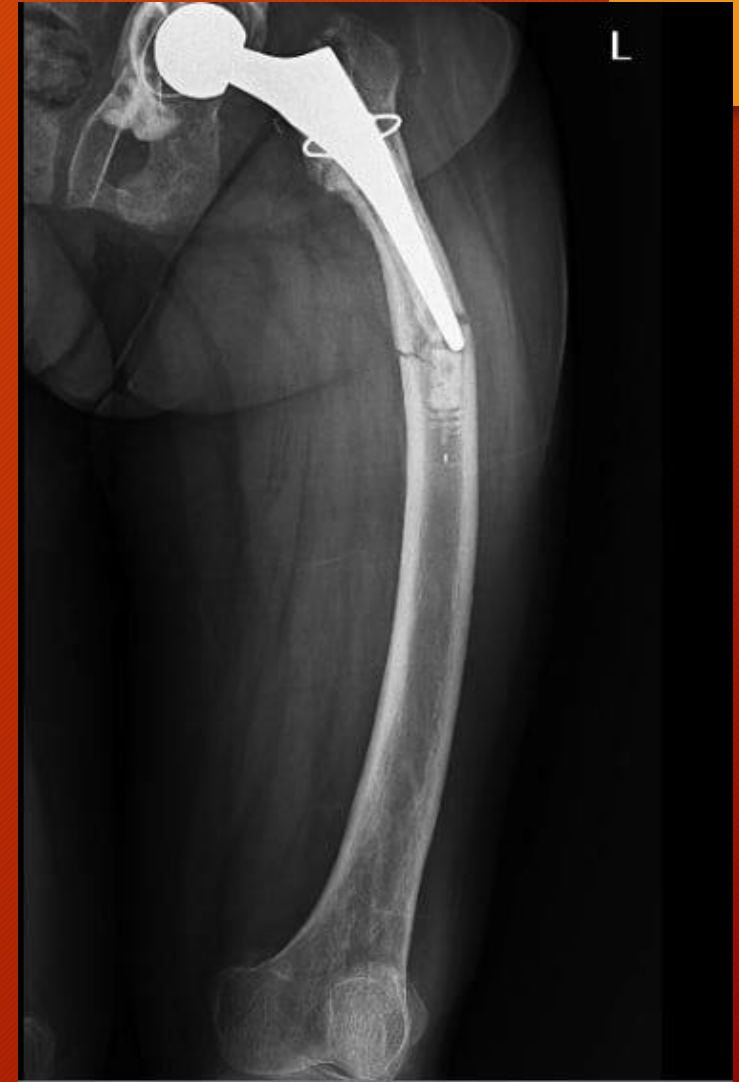

Femoral Stem Revision

بیمارستان فوق تخصصی شریعتی تهران



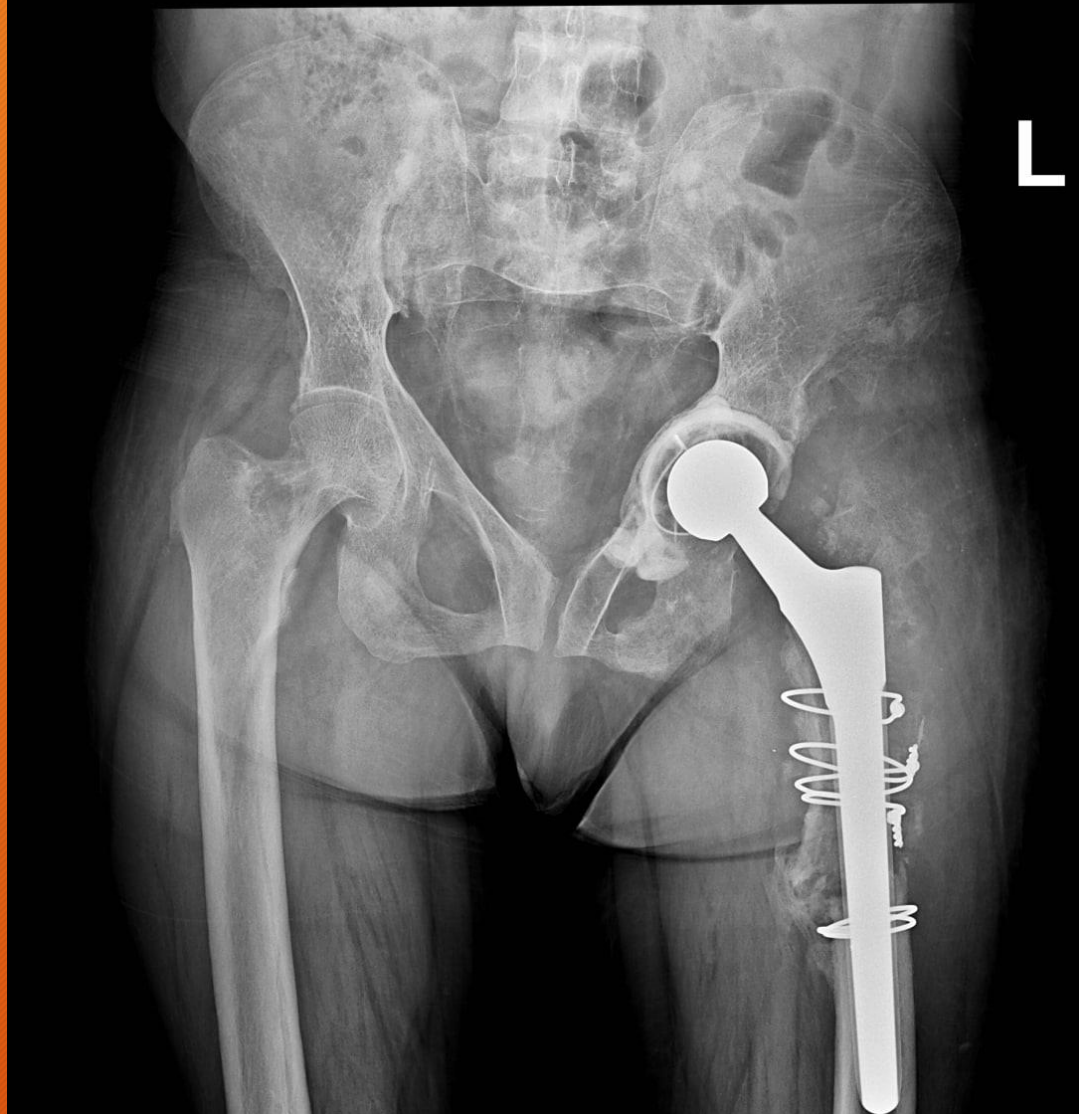

بیمارستان فوق تخصصی شریعتی تهران



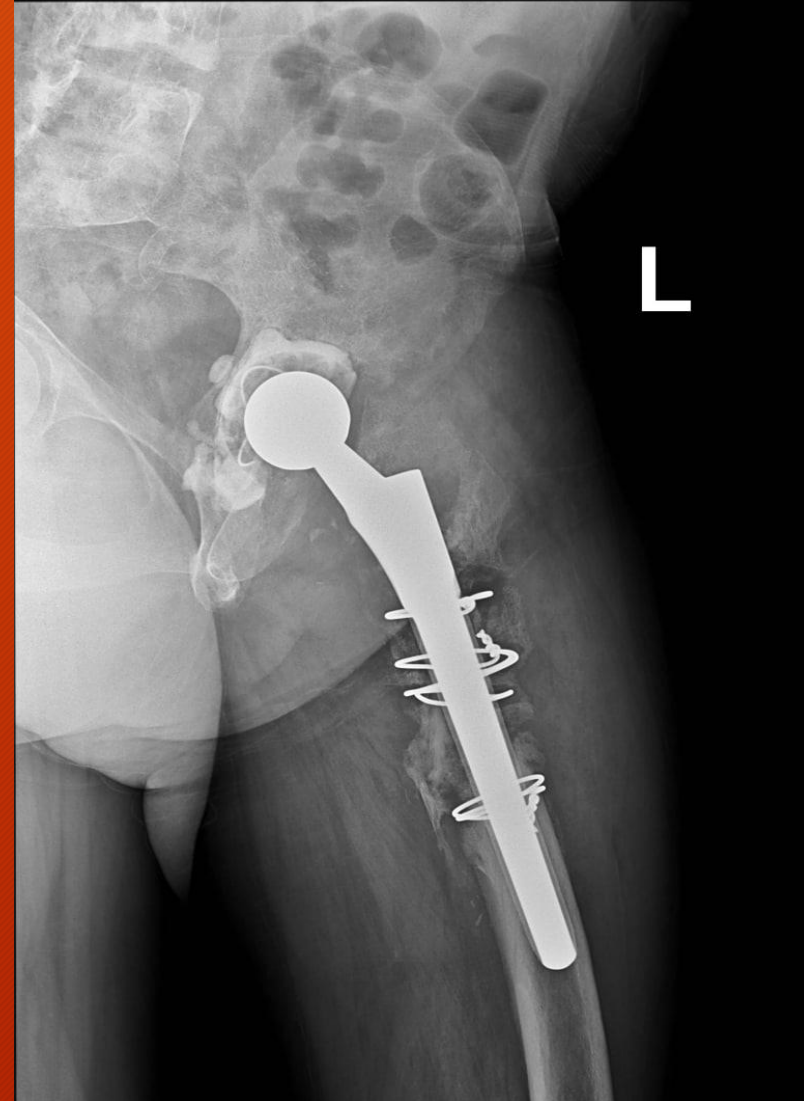

One year later

Lt hip pain

Acetabulum cup protrusion

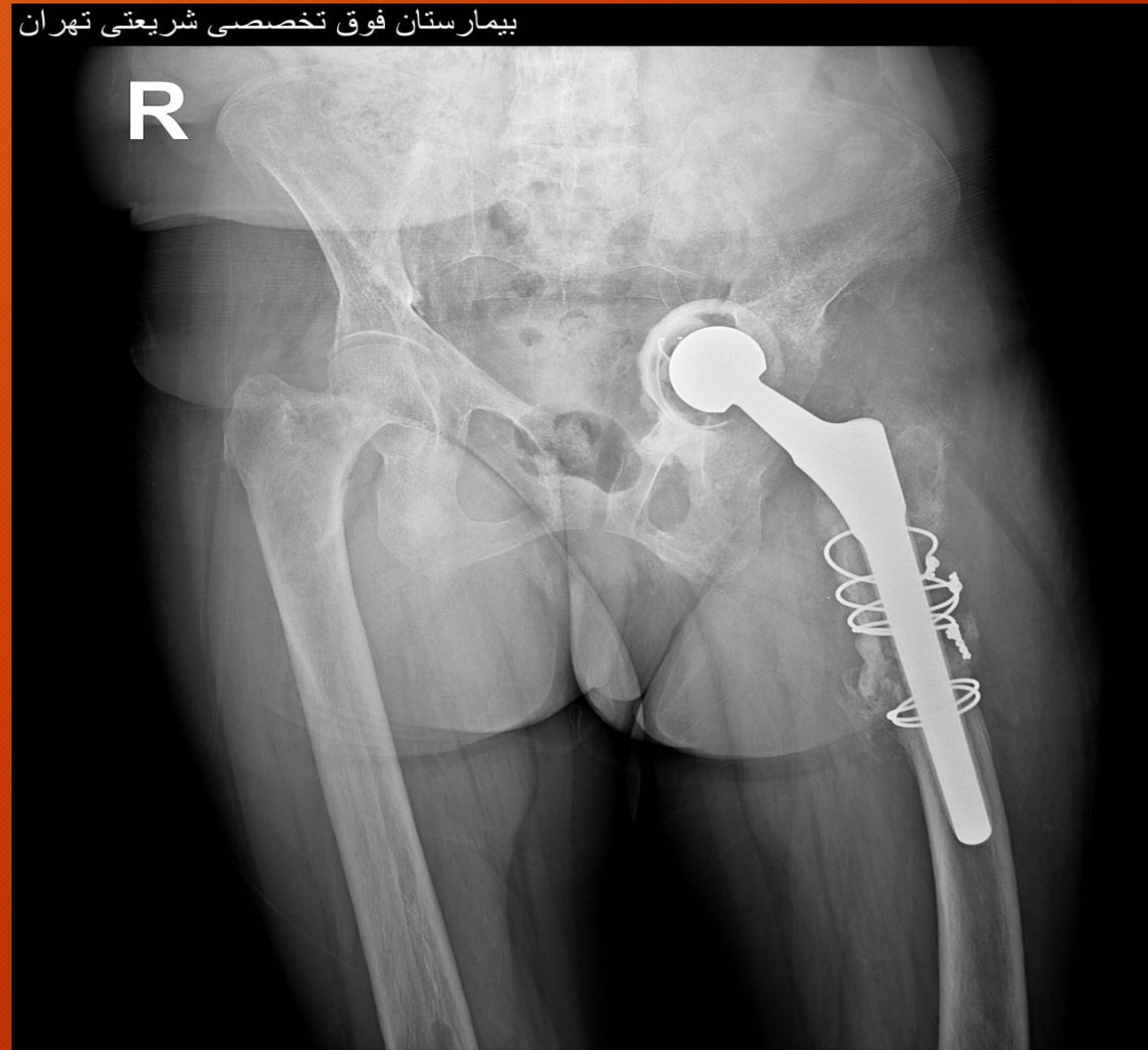

Acetabulum Cup Revision

بیمارستان فوق تخصصی شریعتی تهران



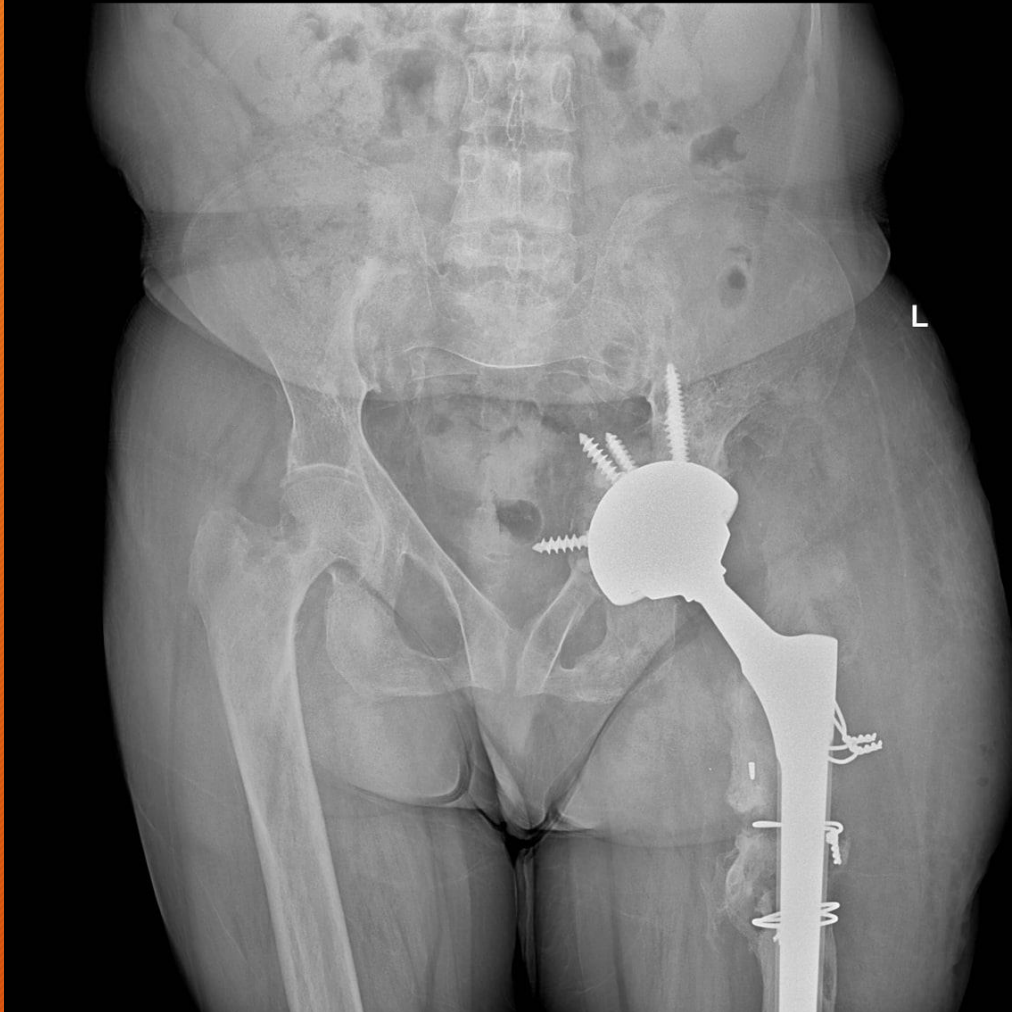

بیمارستان فوق تخصصی شریعتی تهران



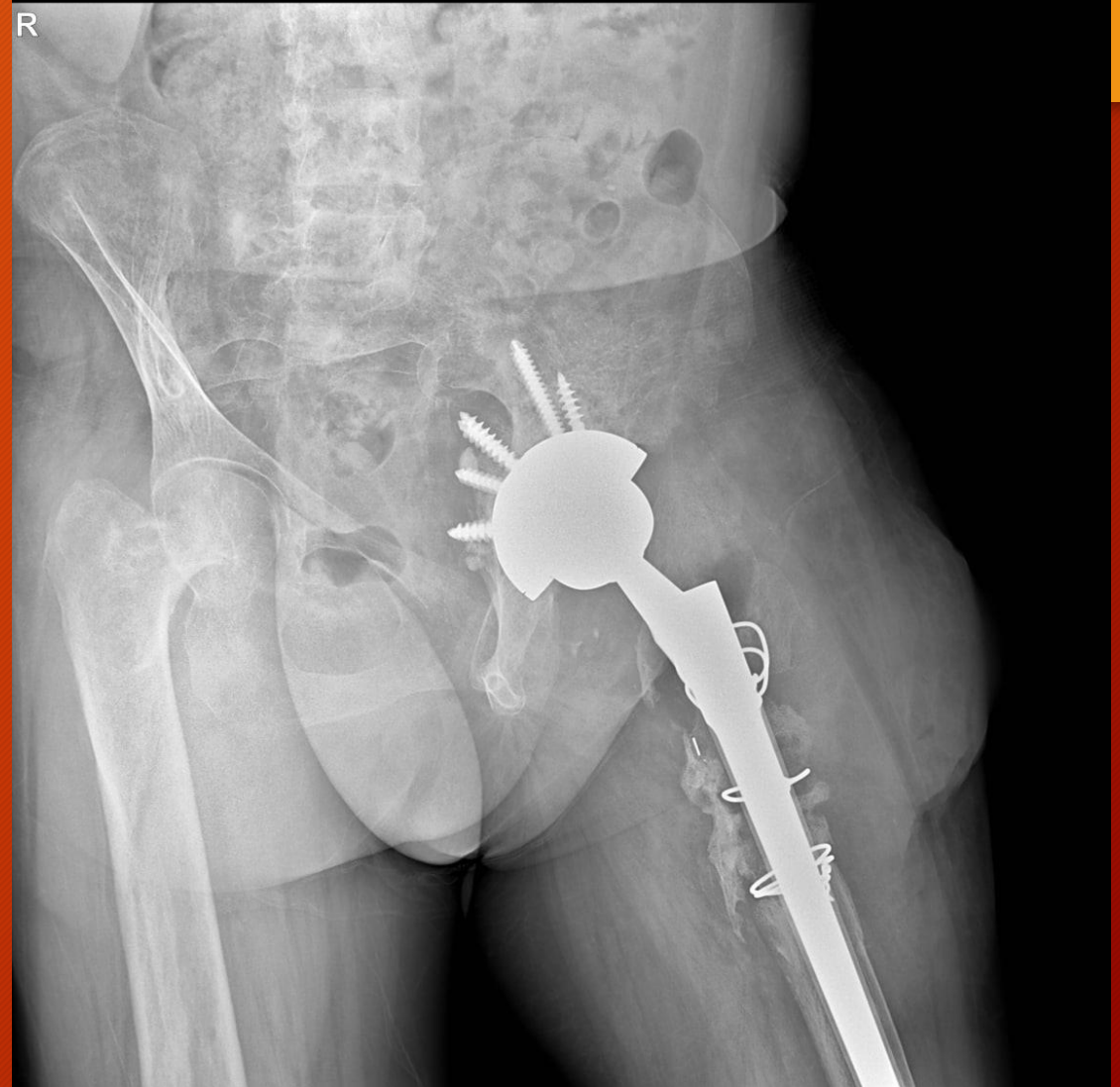

1403.7.7

43 y/o

Rt hip pain

Rt femoral
neck fx



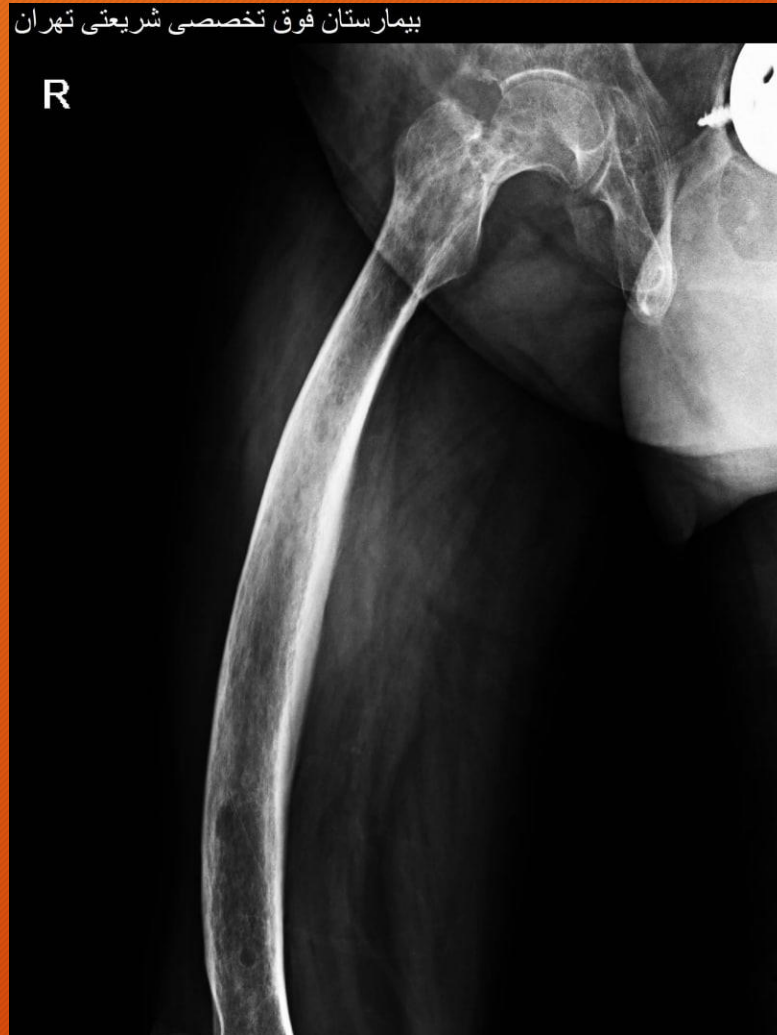

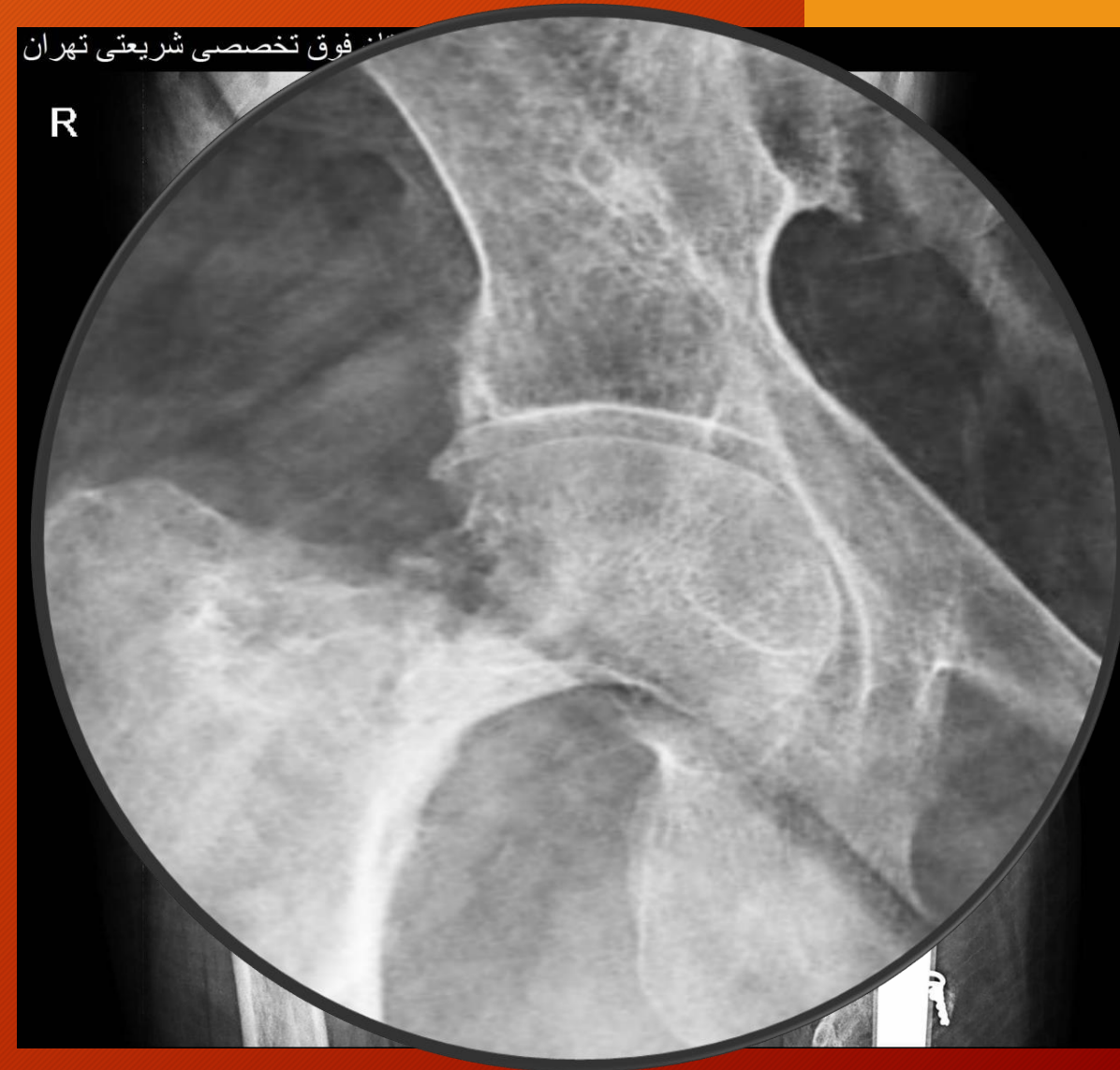

Rt THA

بیمارستان فوق تخصصی شریعتی تهران

R



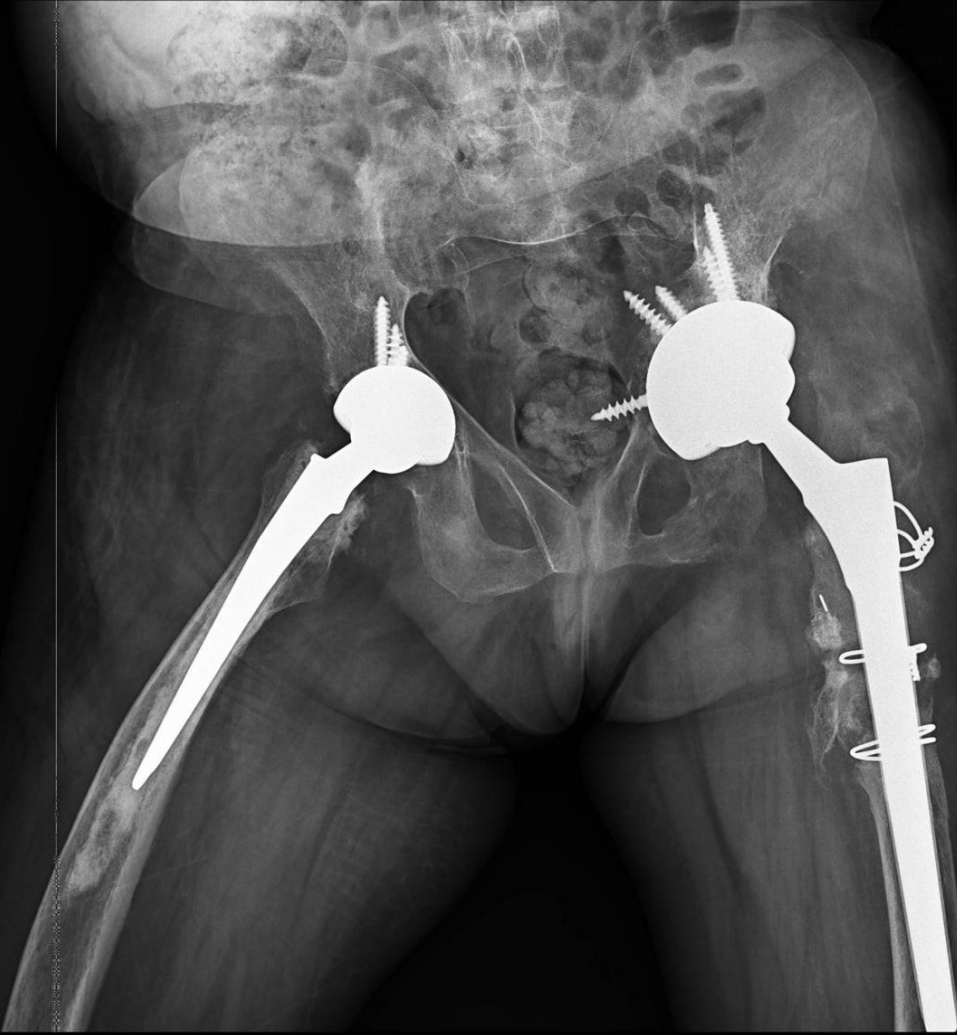

بیمارستان فوق تخصصی شریعتی تهران

R



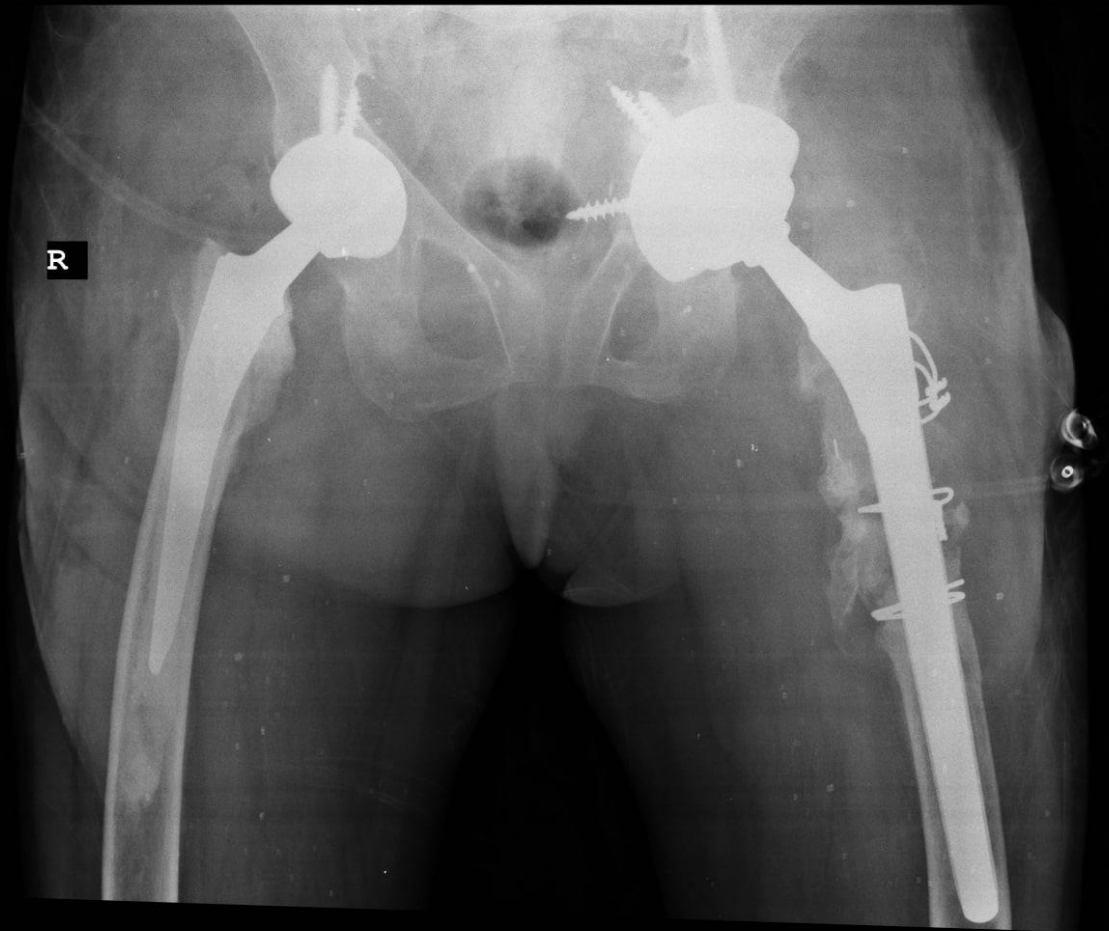

Rt THA - ESKANDARI ELHAM

5 days ago

Rt knee arthrotomy because of knee septic arthritis



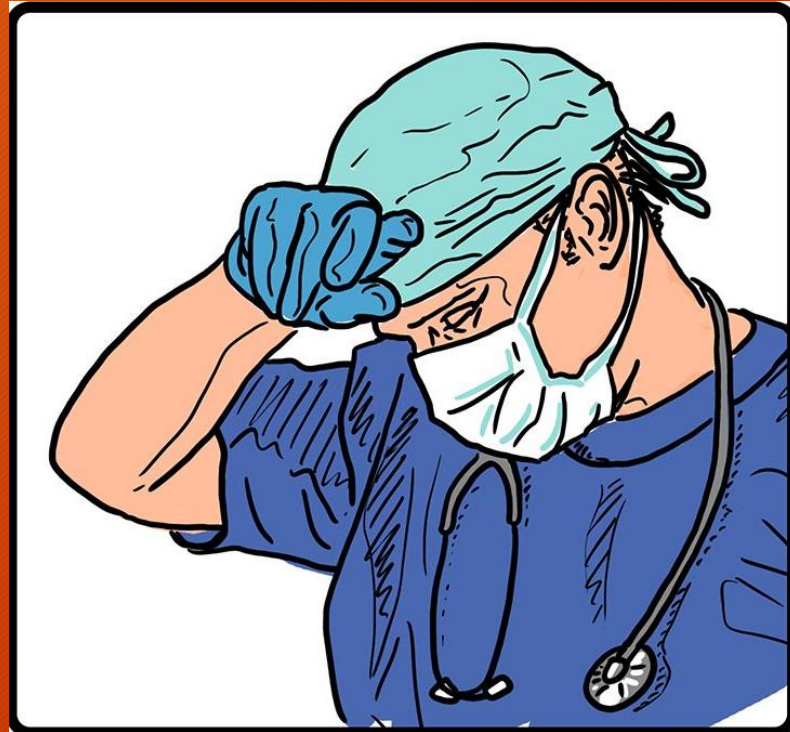

94 y/o woman

Lt hip pain

Simple falling



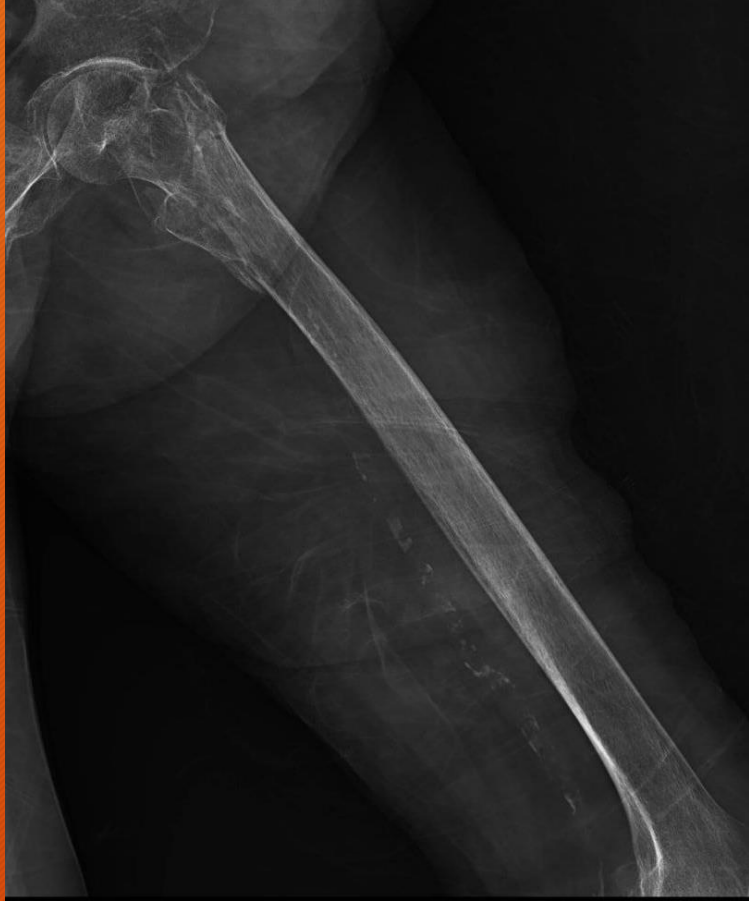

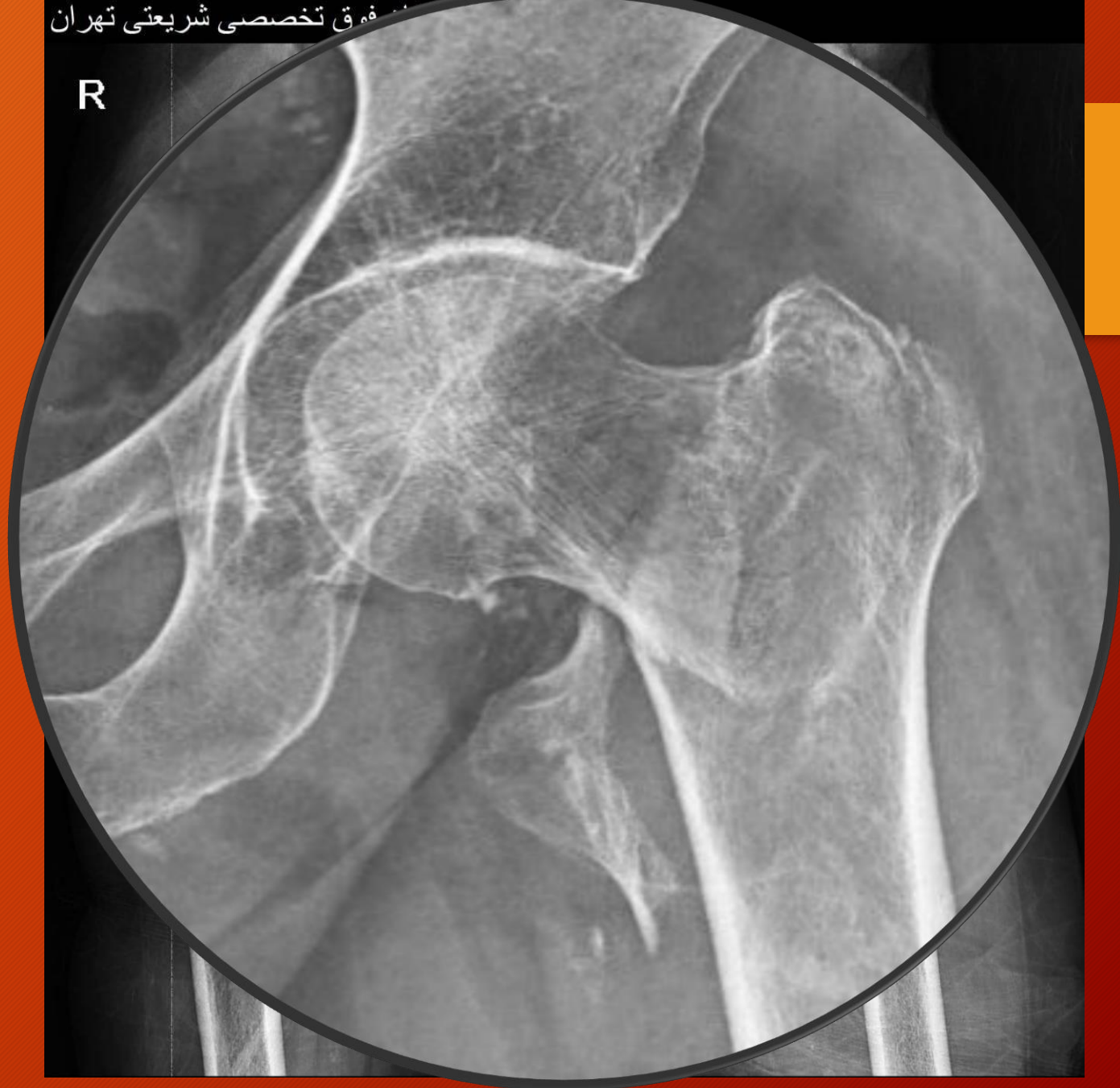

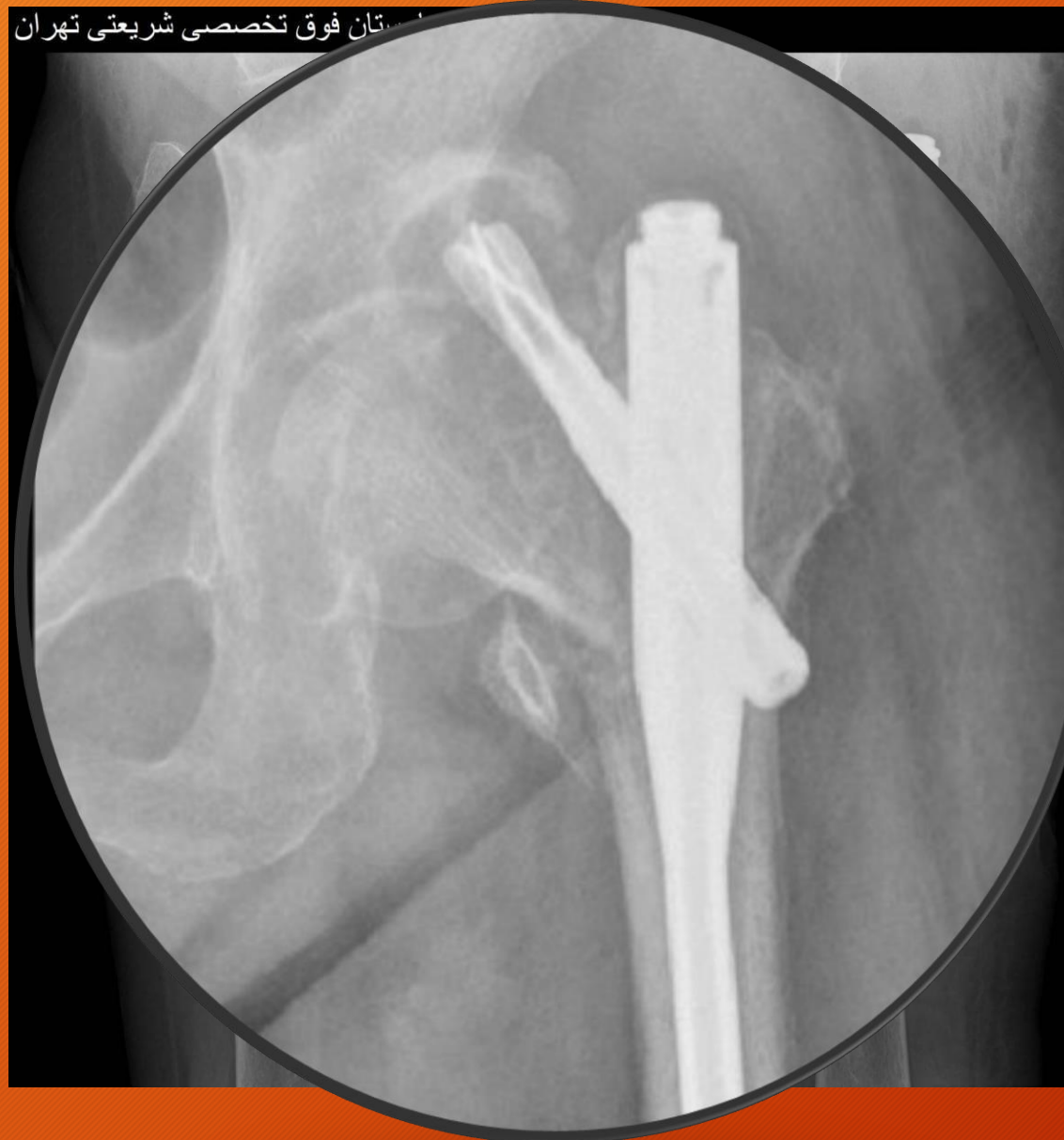

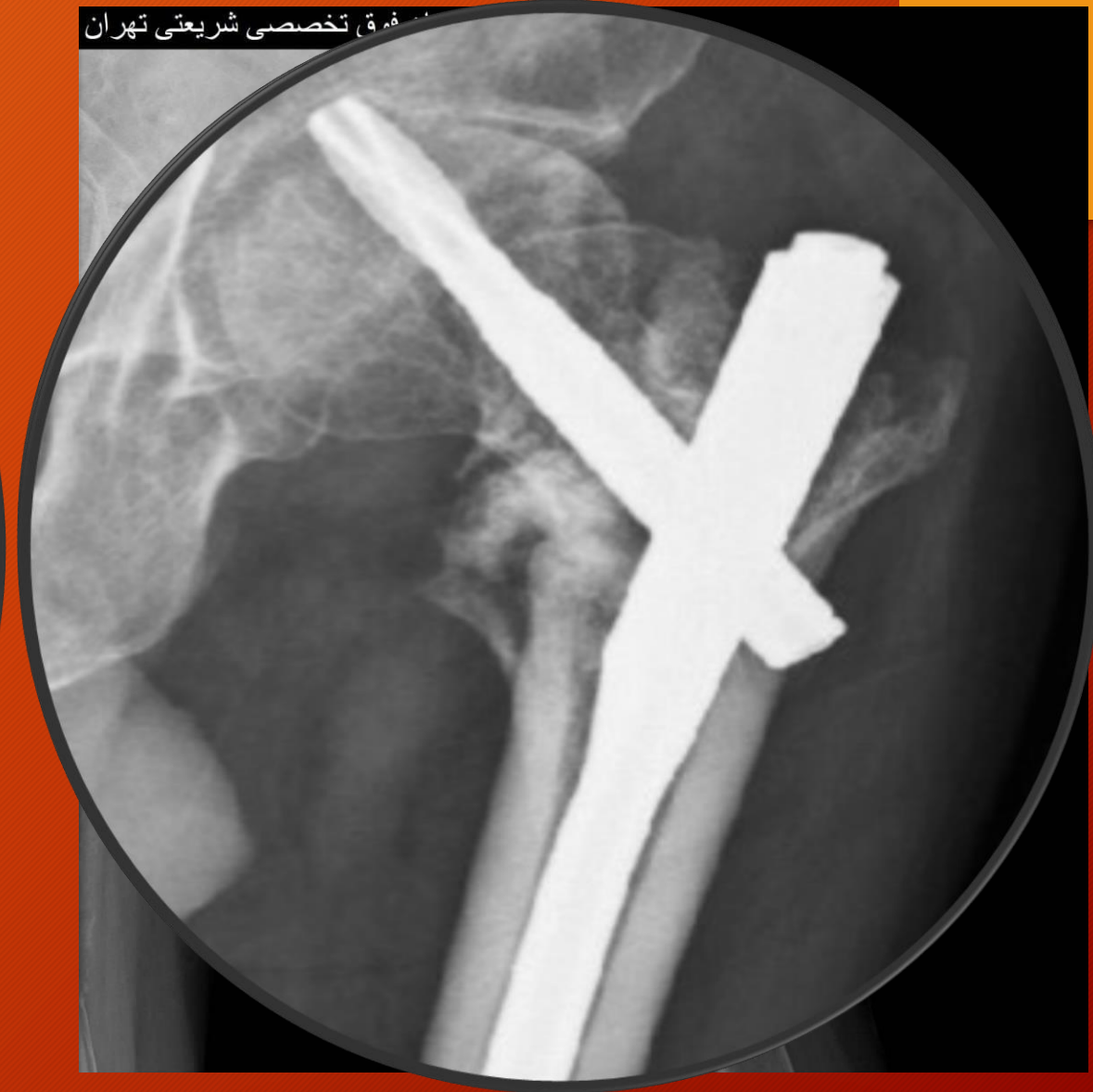

14 y/o boy

Rt hip pain

History of SCFE





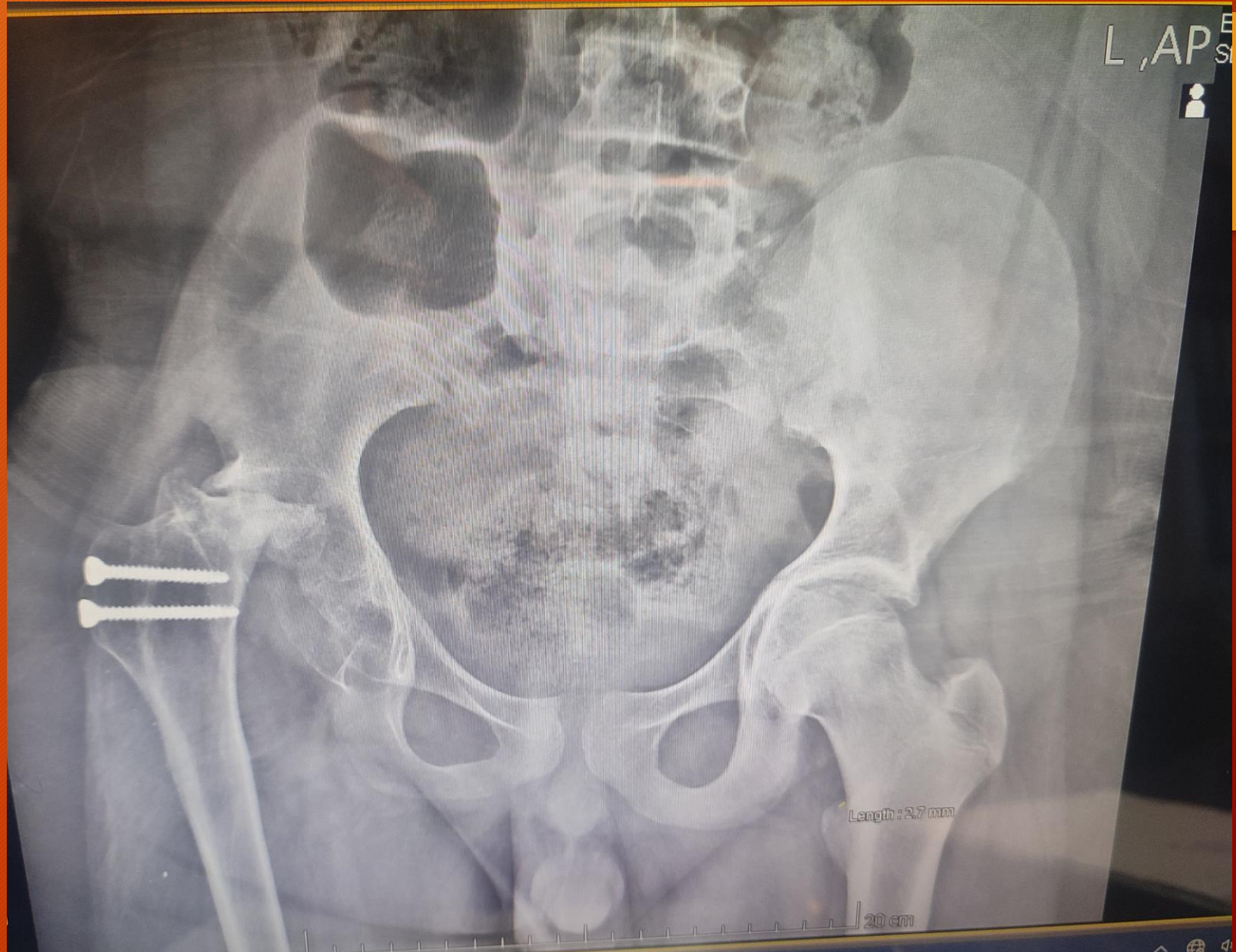

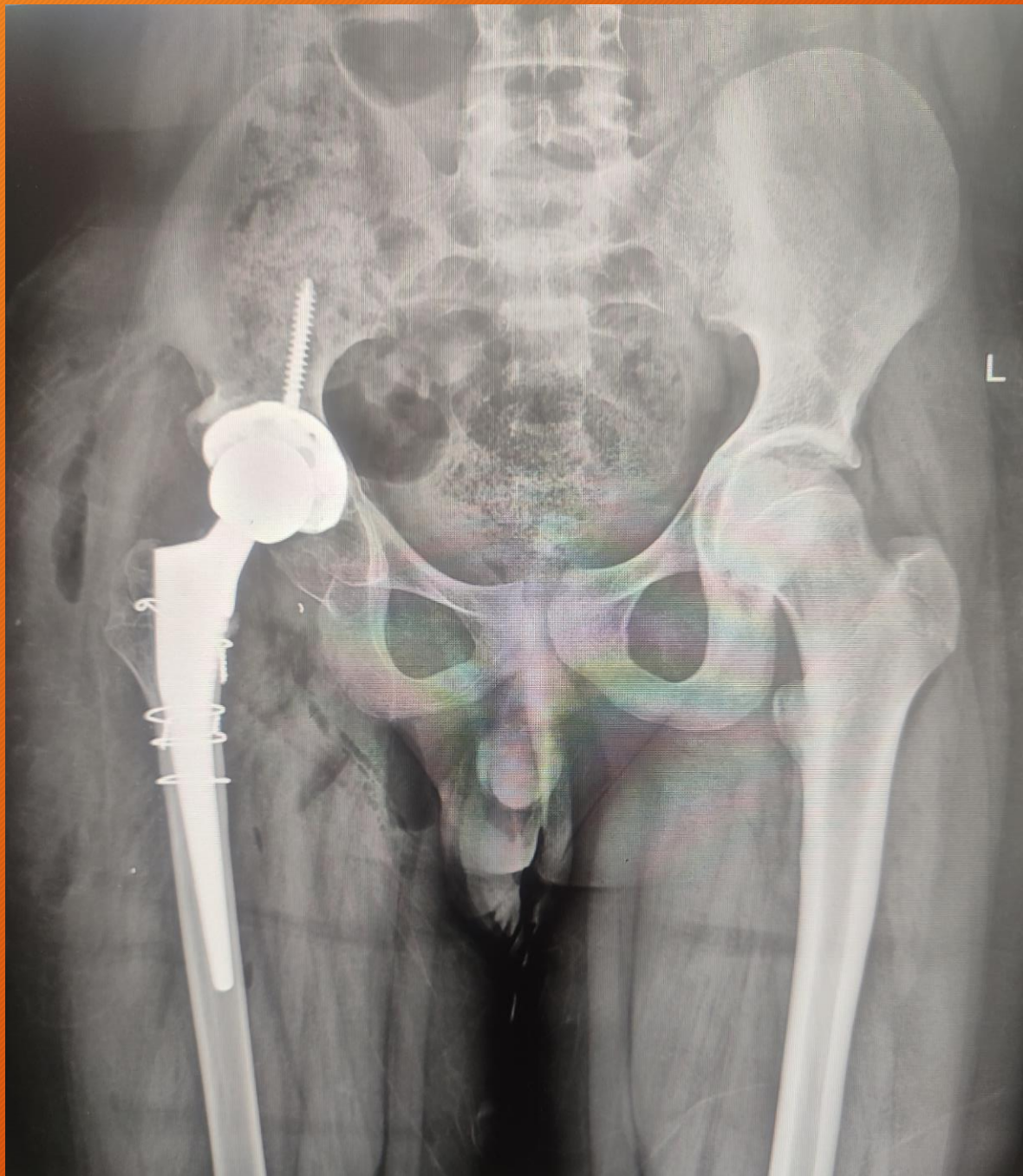

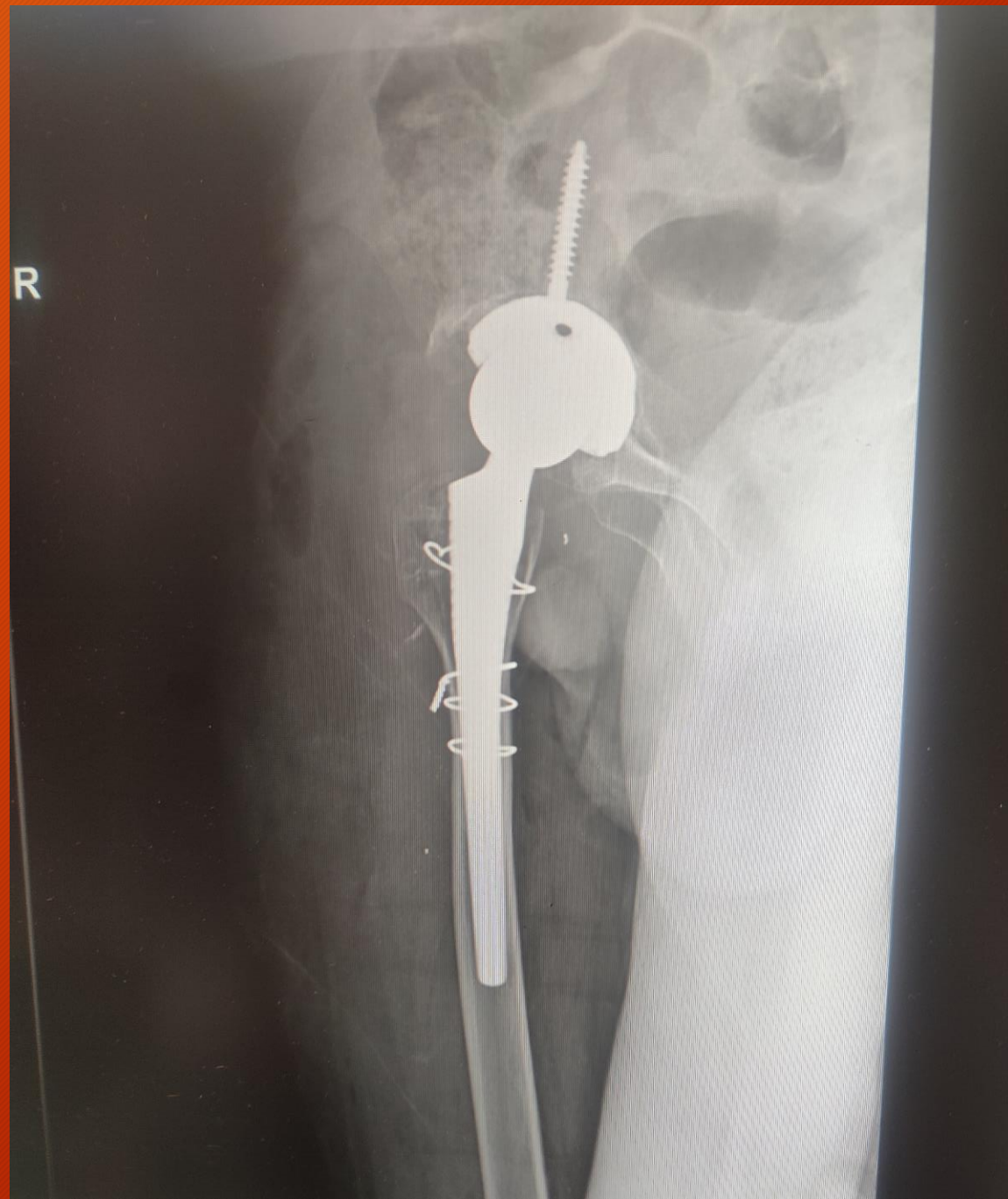

76 y/o woman

Rt femoral neck Fx



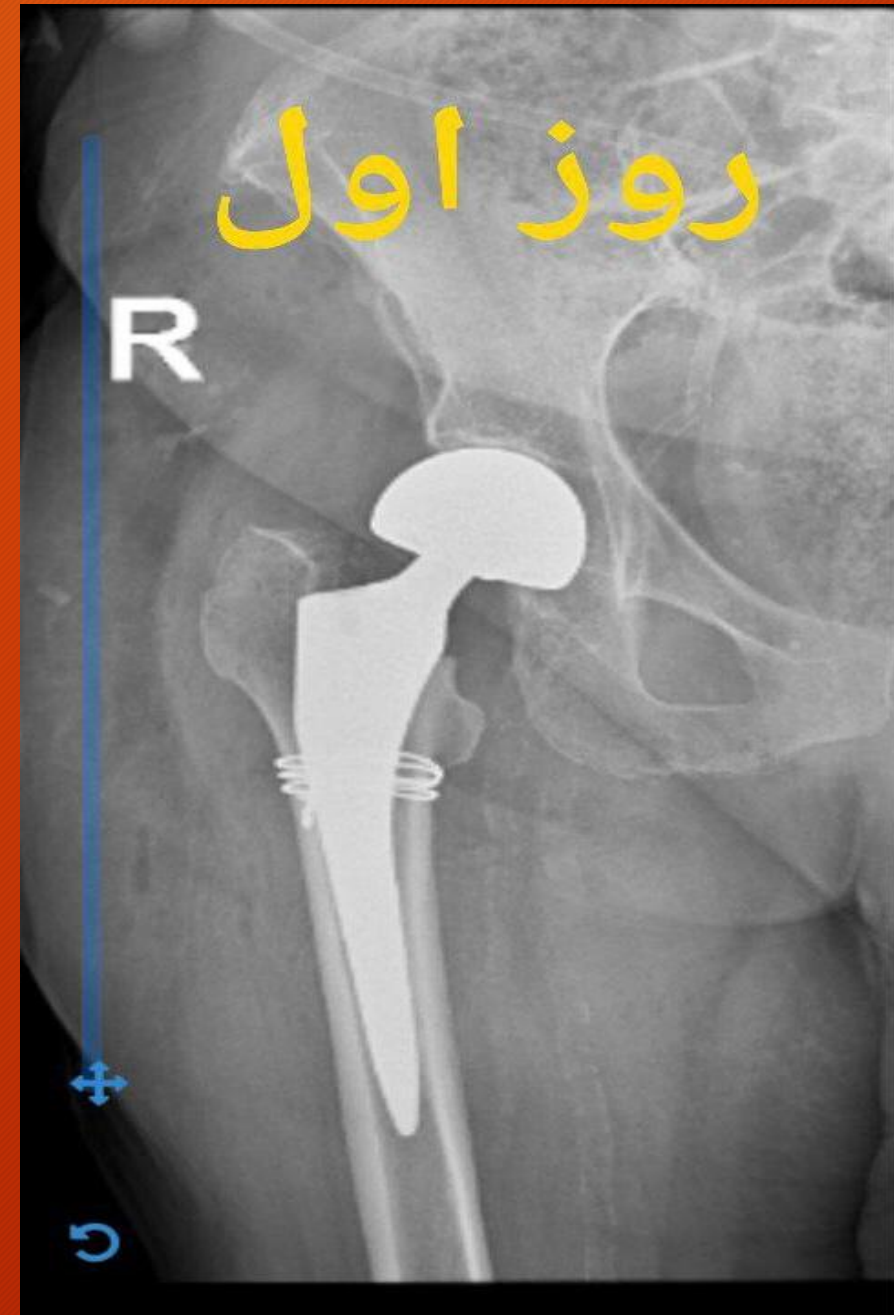

3 months after hemiarthroplasty

بیمارستان فوق تخصصی شریعتی تهران



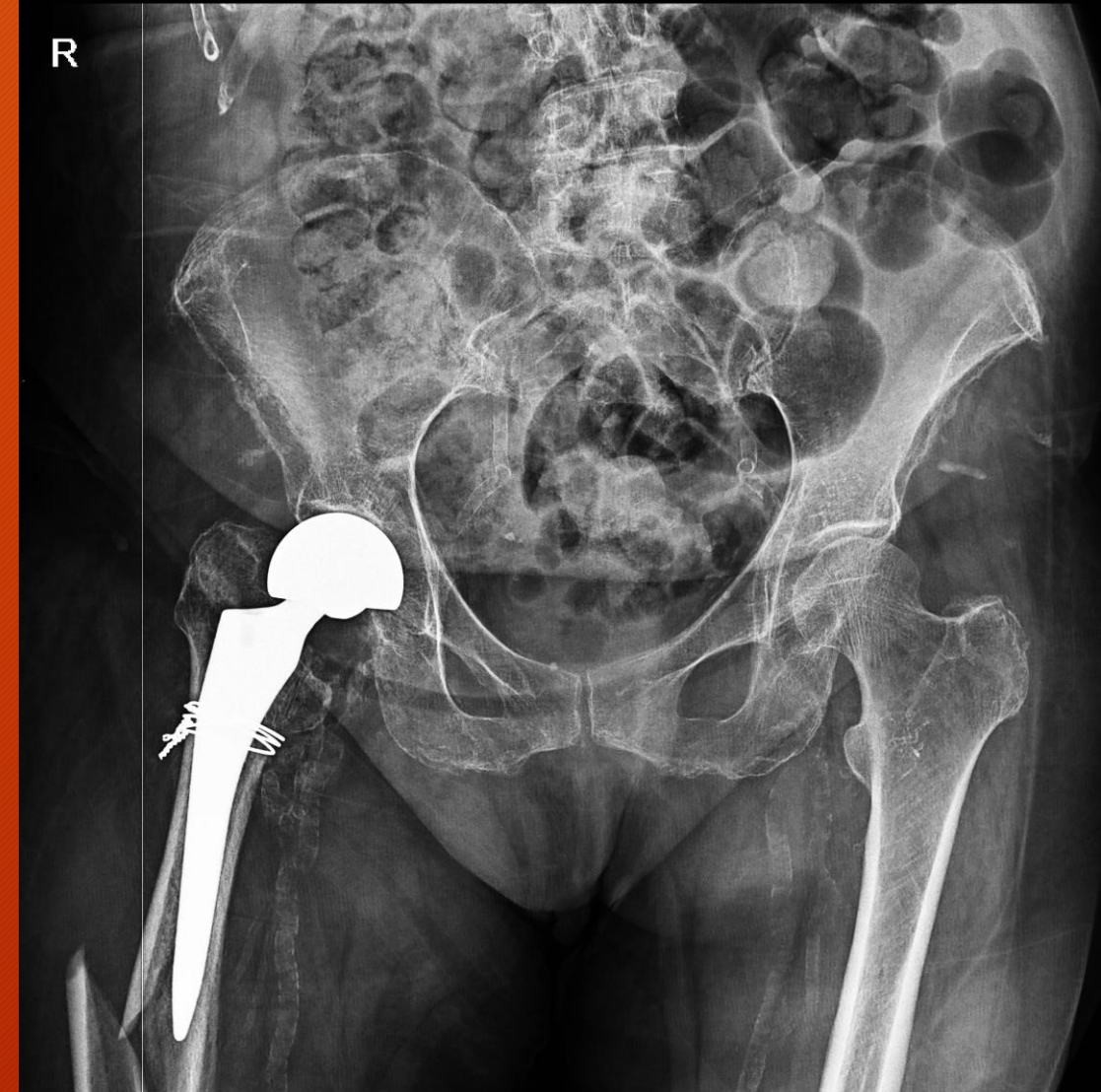

بیمارستان فوق تخصصی شریعتی تهران

R

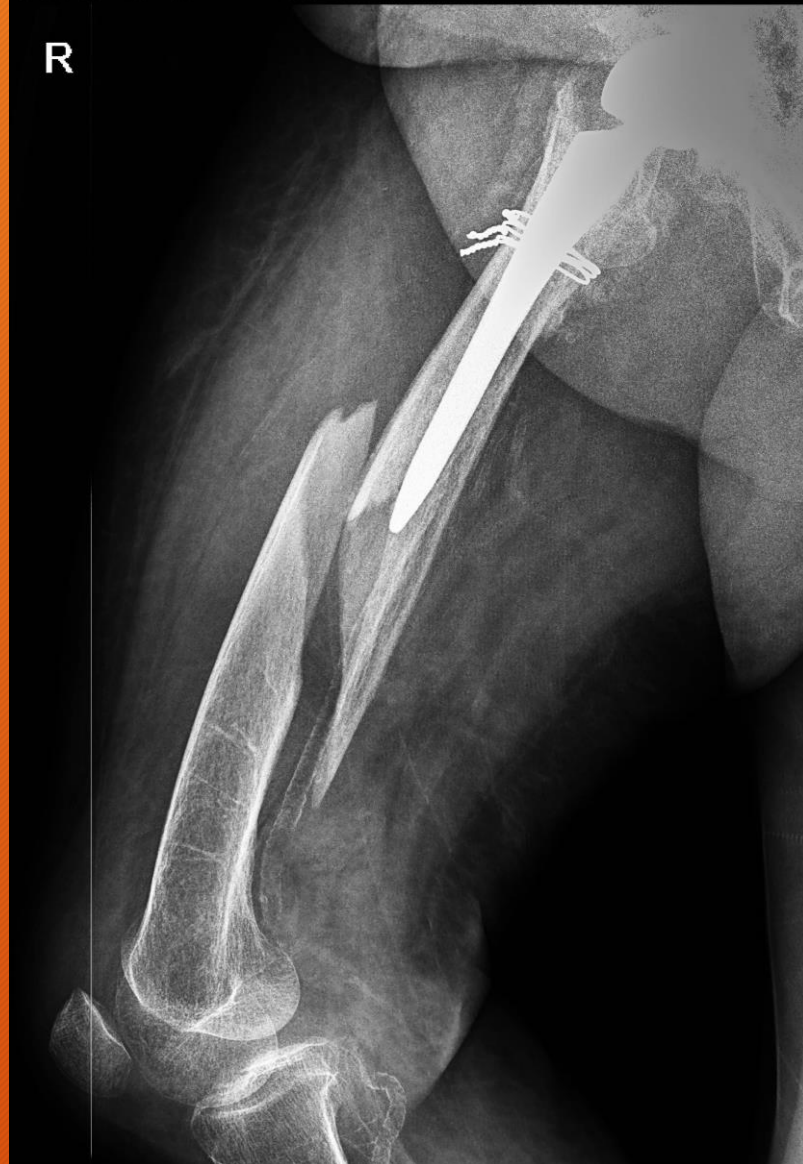

بیمارستان فوق تخصصی شریعتی تهران

R

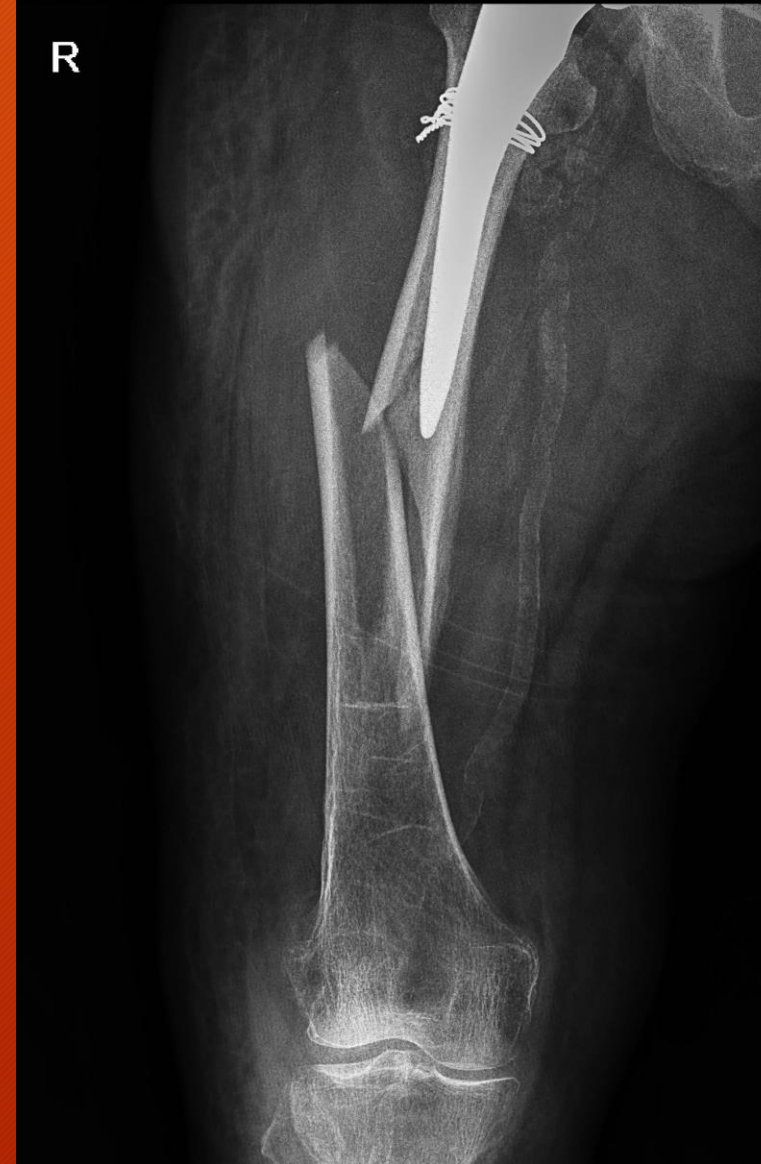

بیمارستان فوق تخصصی شریعتی تهران



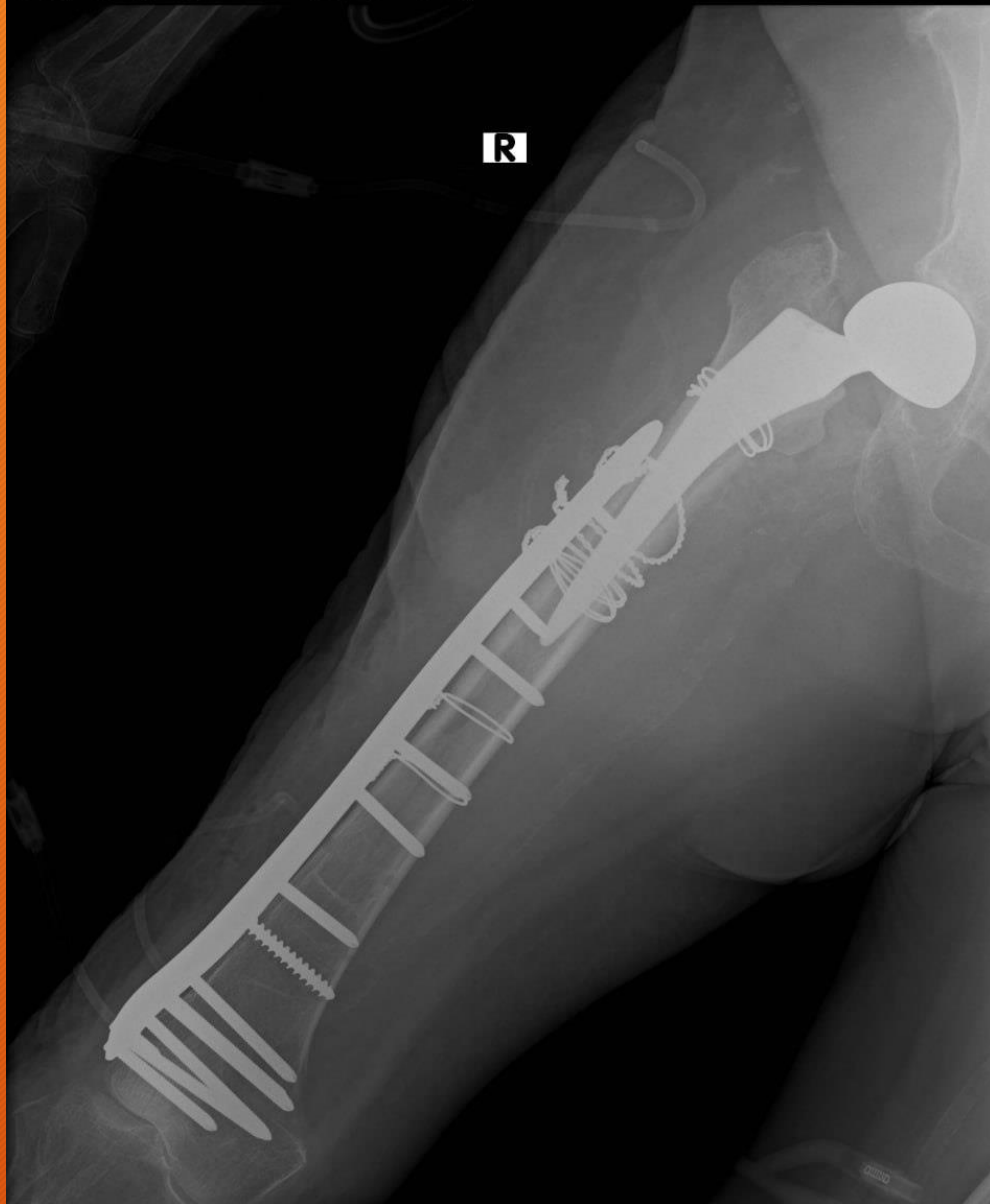

بیمارستان فوق تخصصی شریعتی تهران





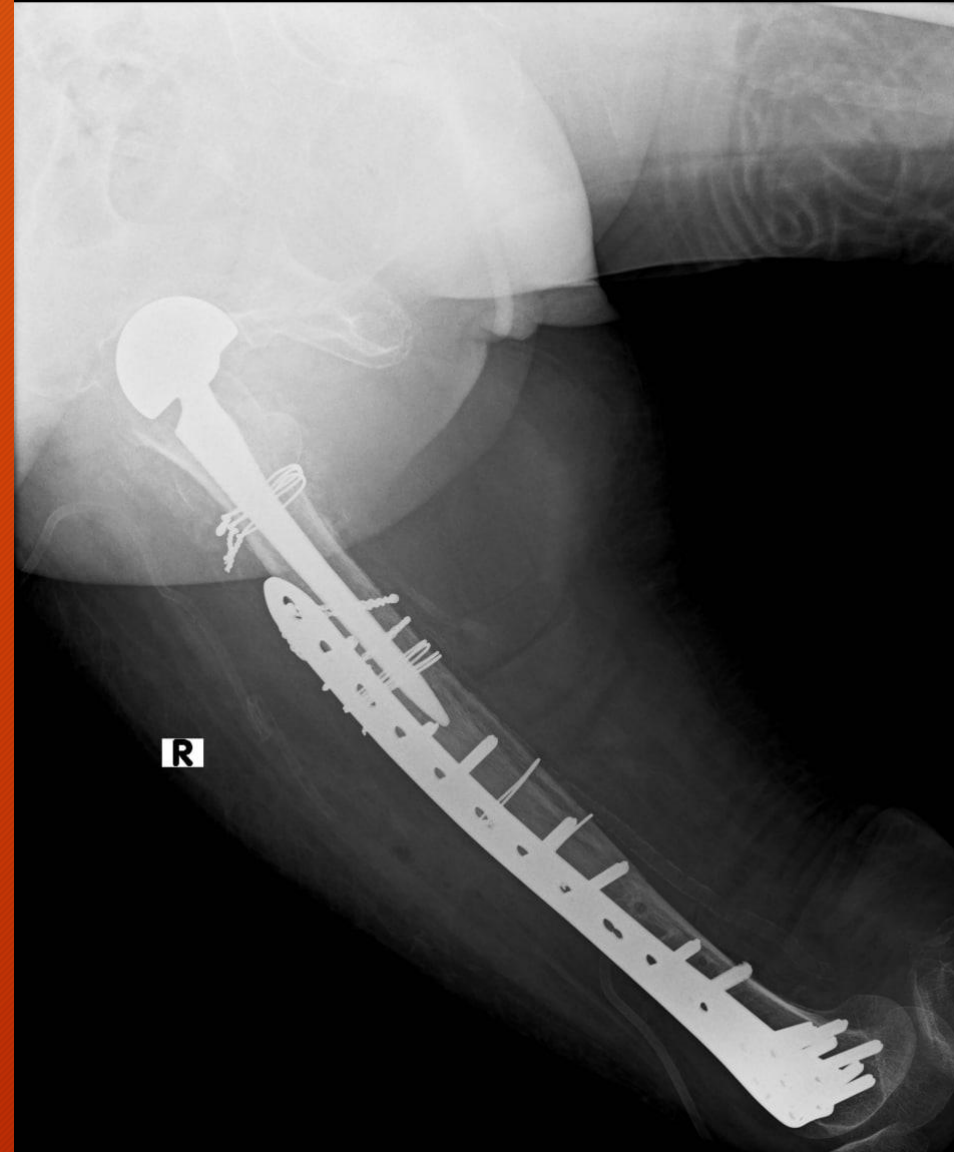

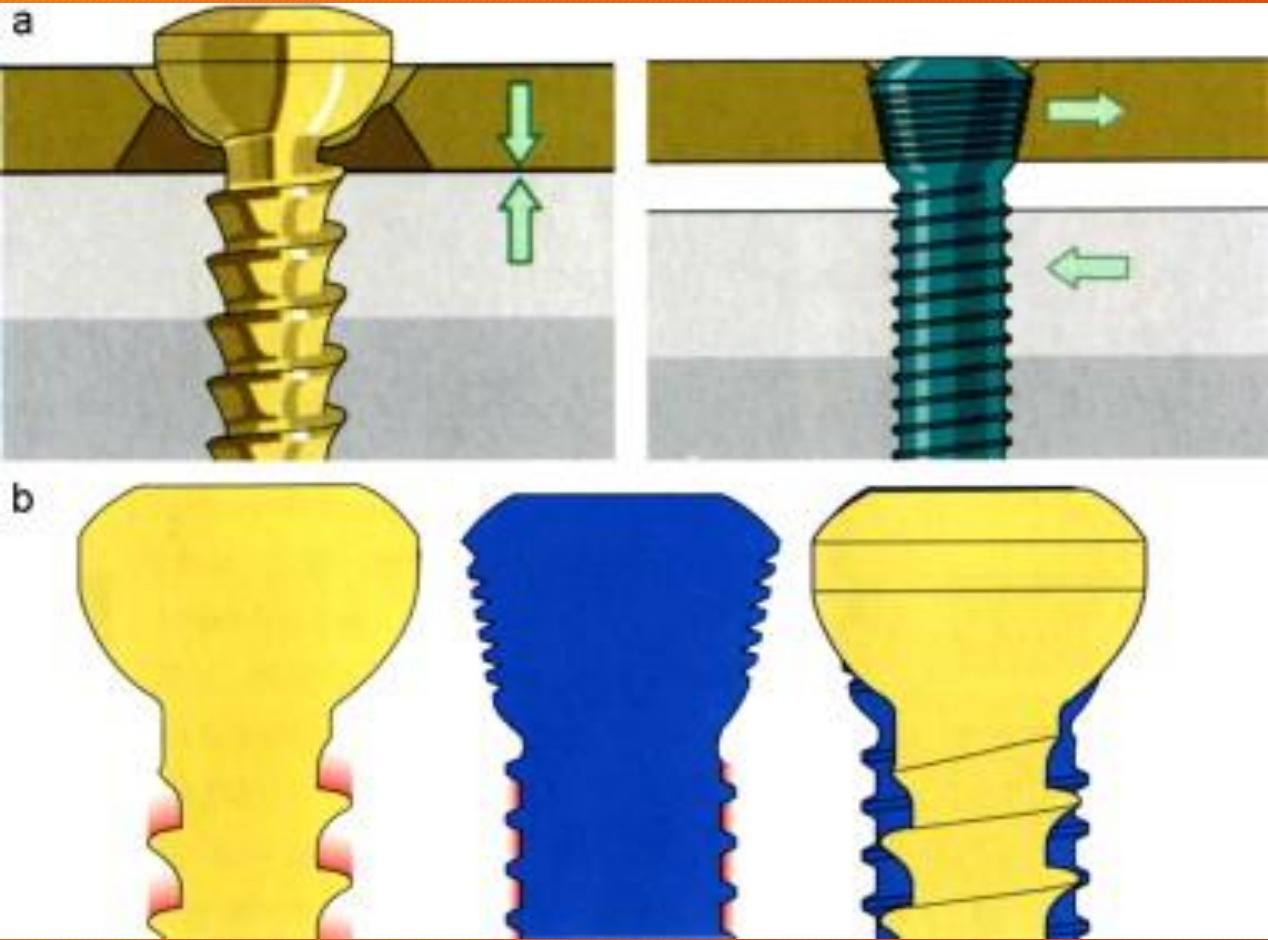

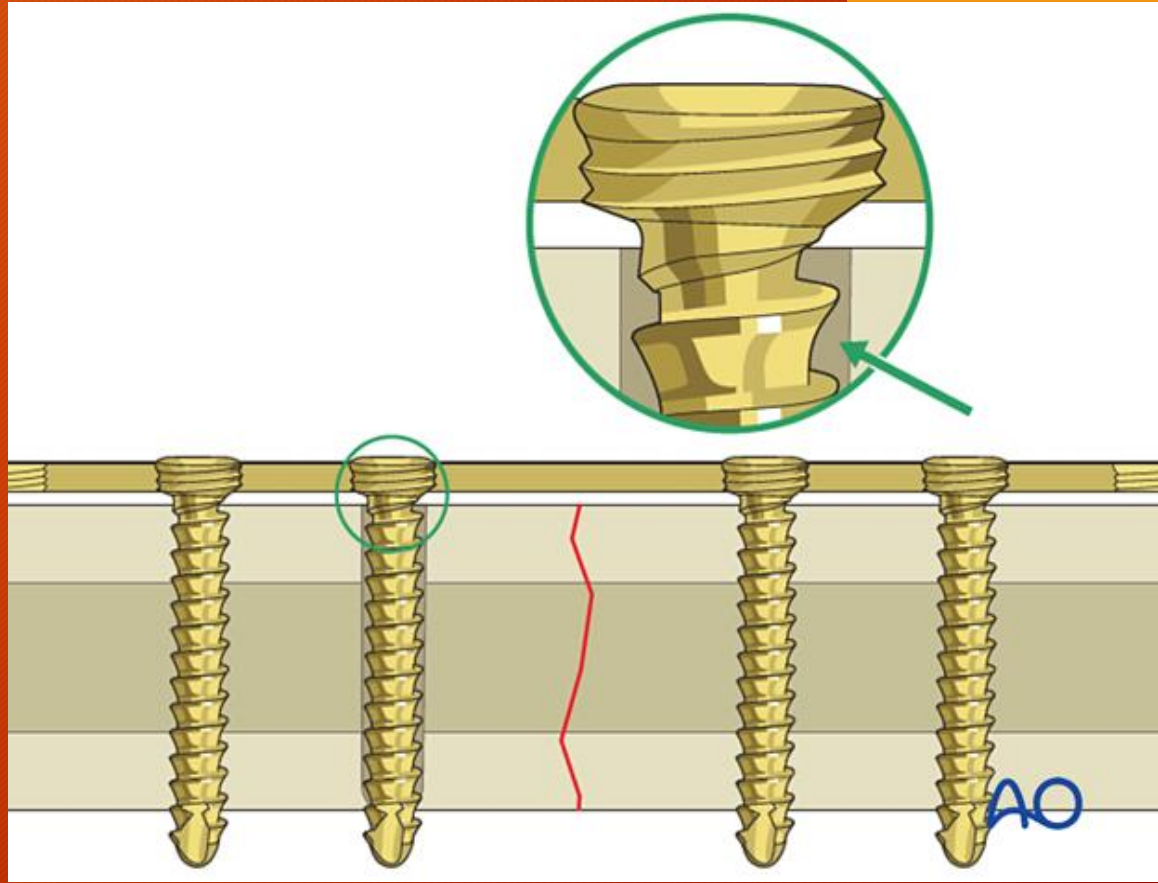

74 y/o female

Rt ankle sprain



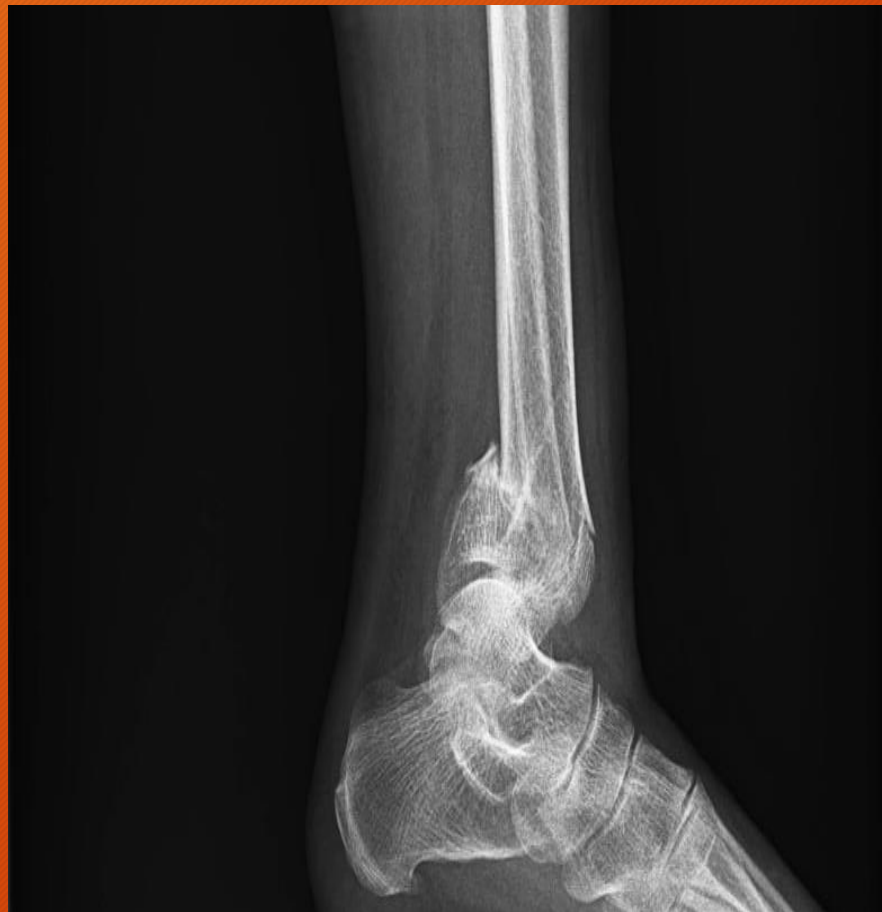

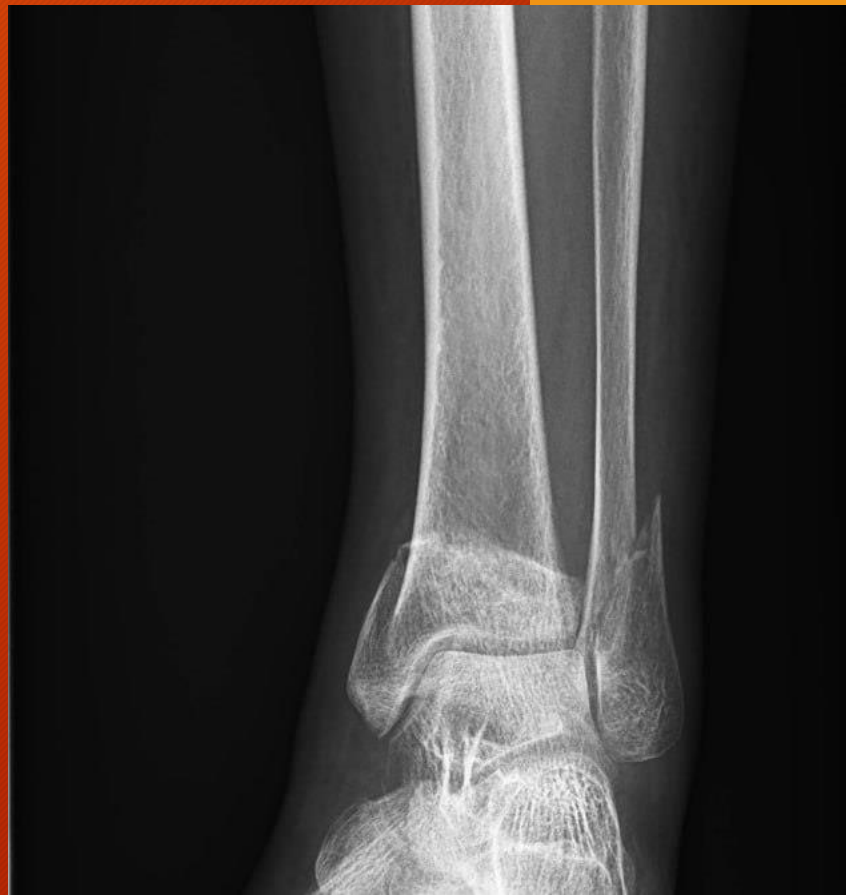

Post op



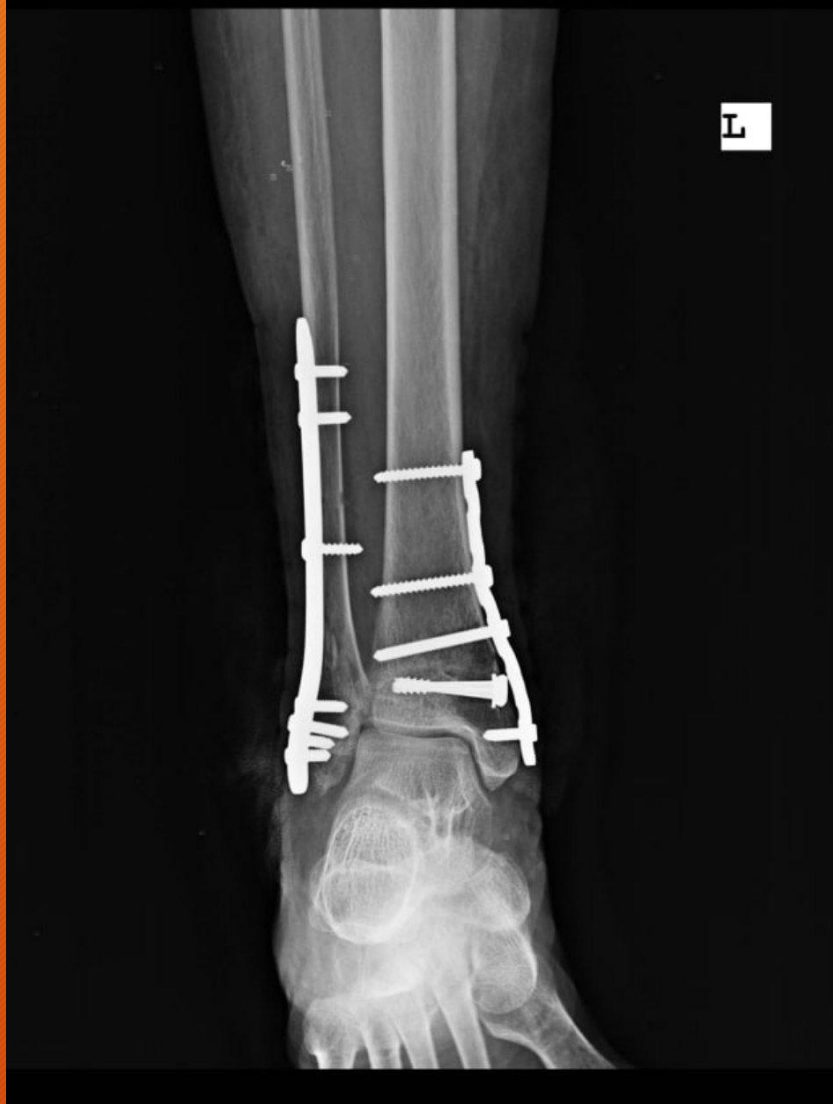

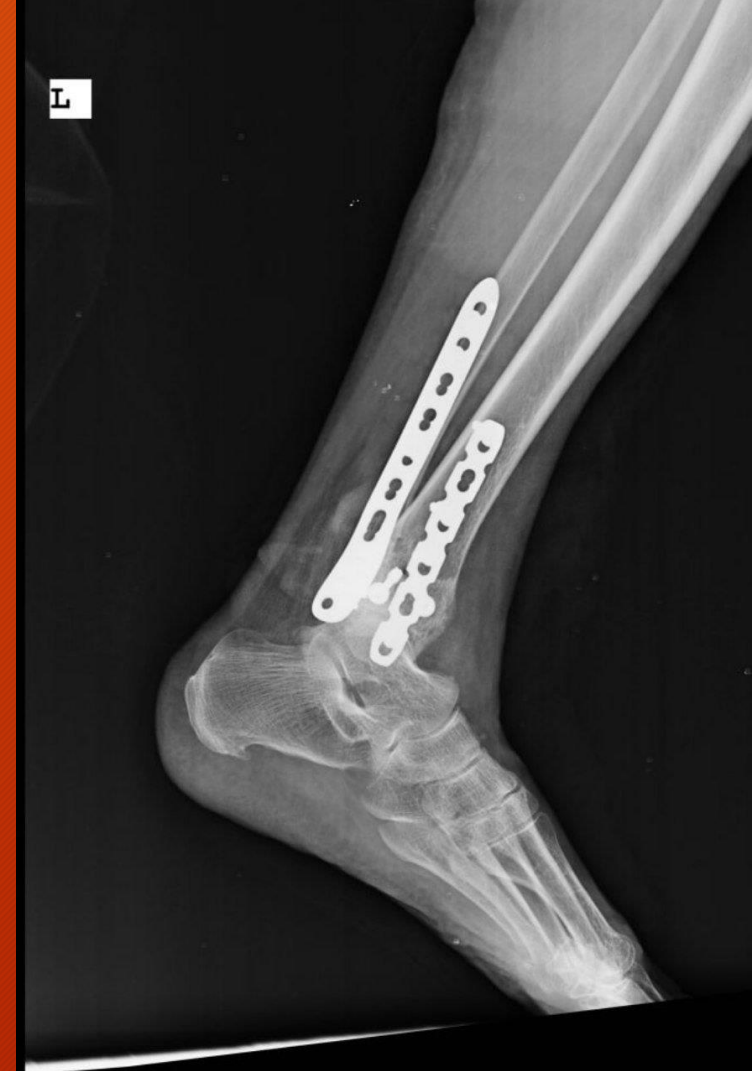

2 weeks later



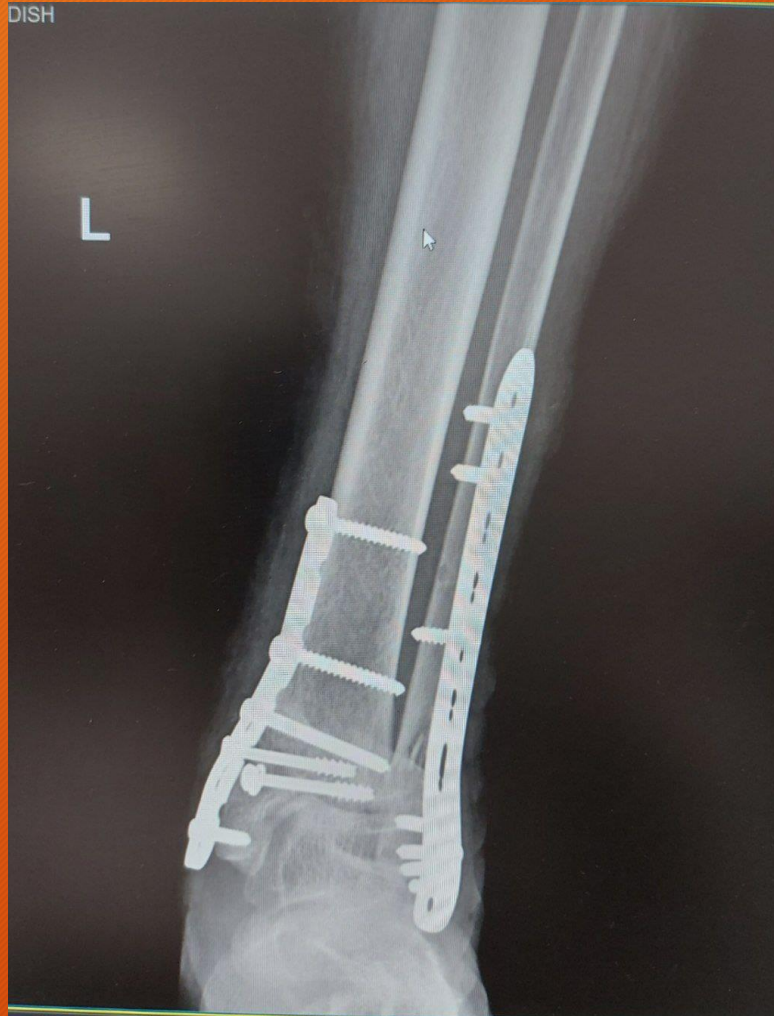

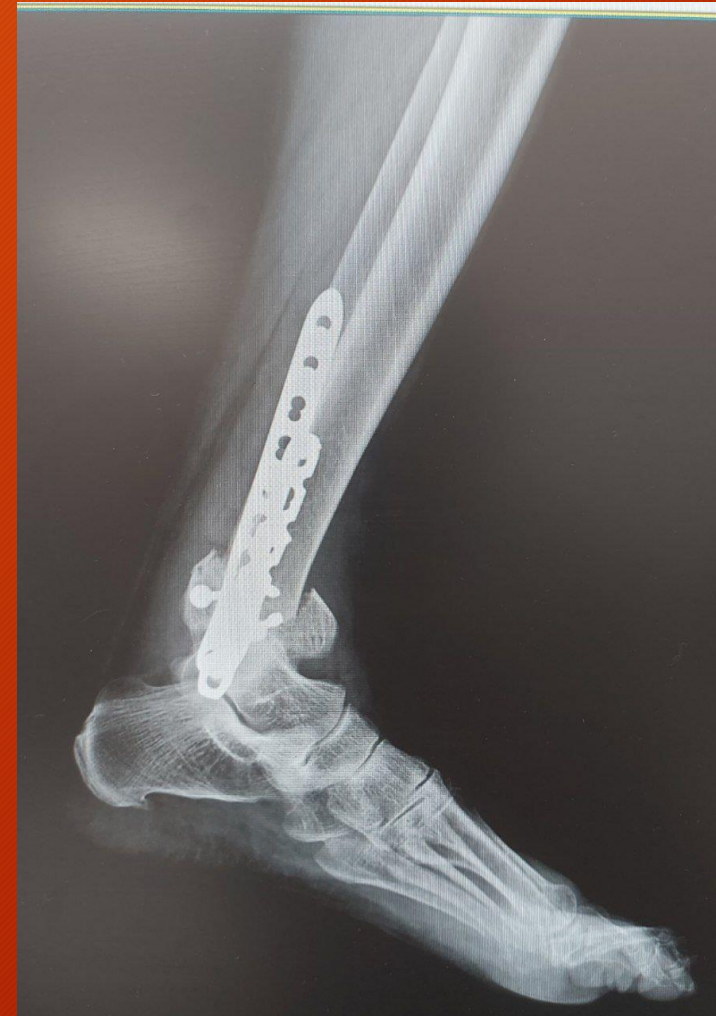

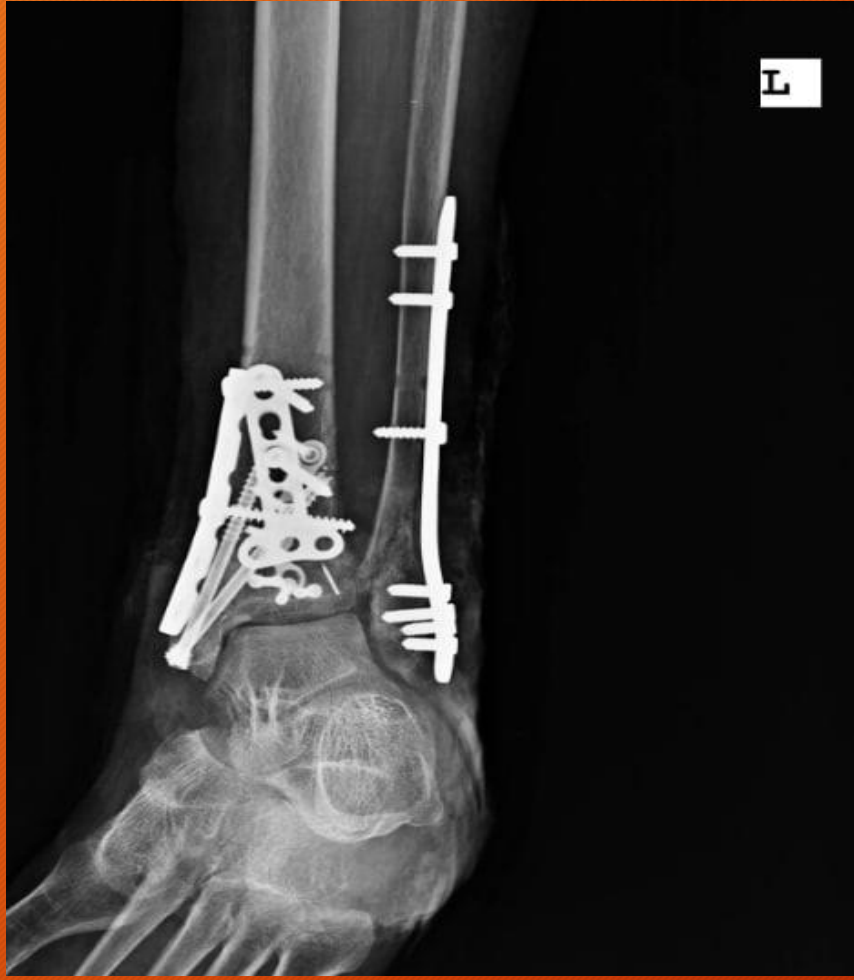

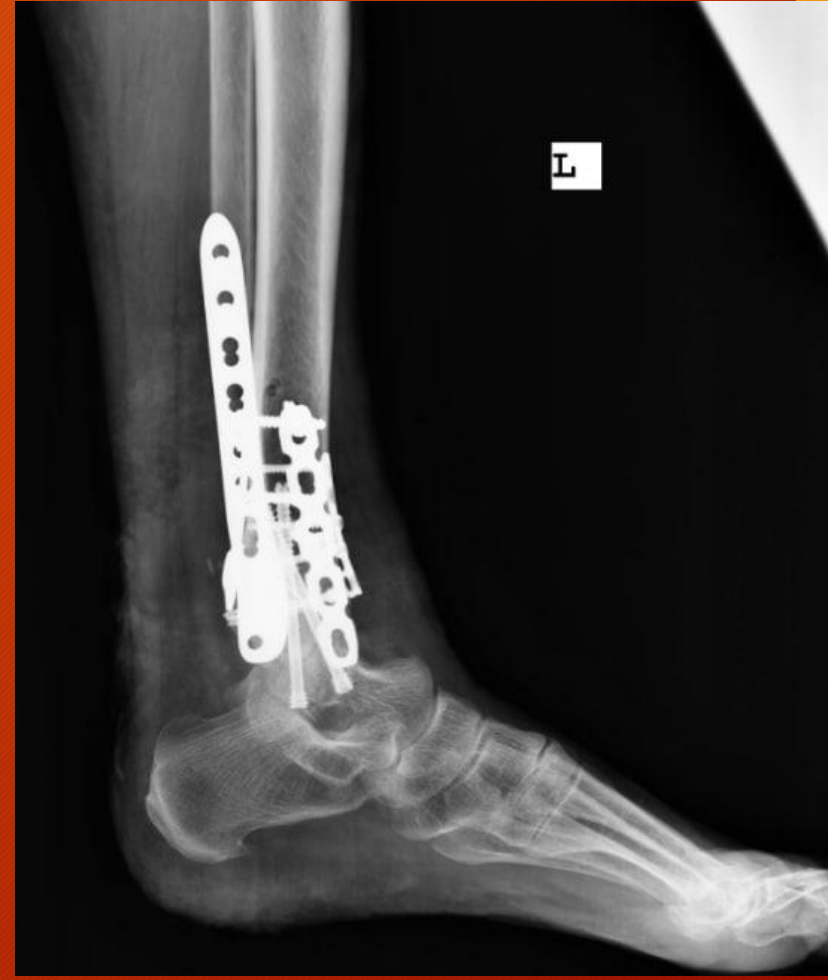

ATYPICAL FEMUR FX

65 y/o female

RA

Minor trauma

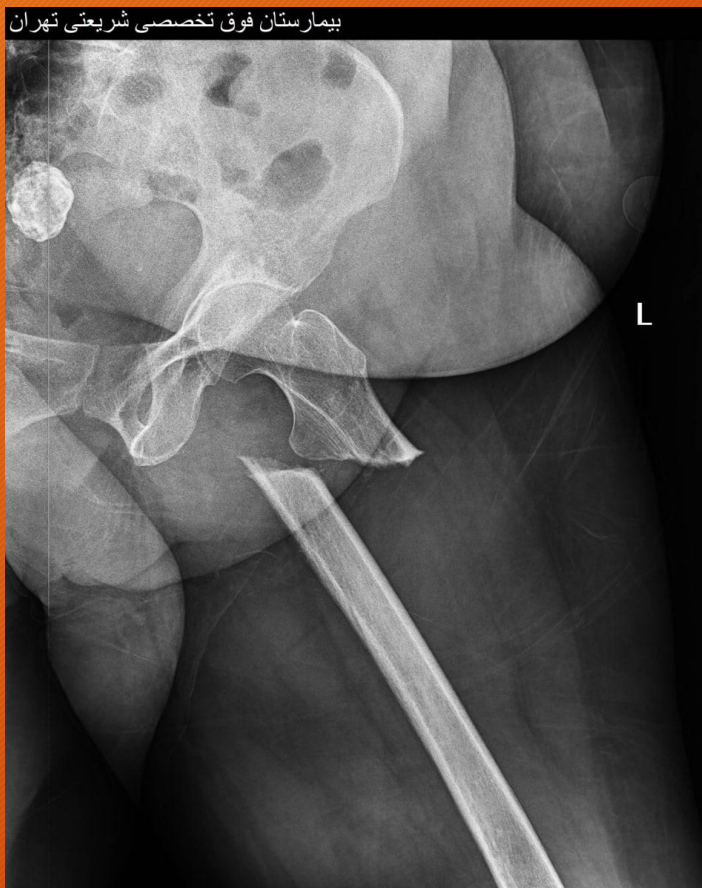

بیمارستان فوق تخصصی شریعتی تهران

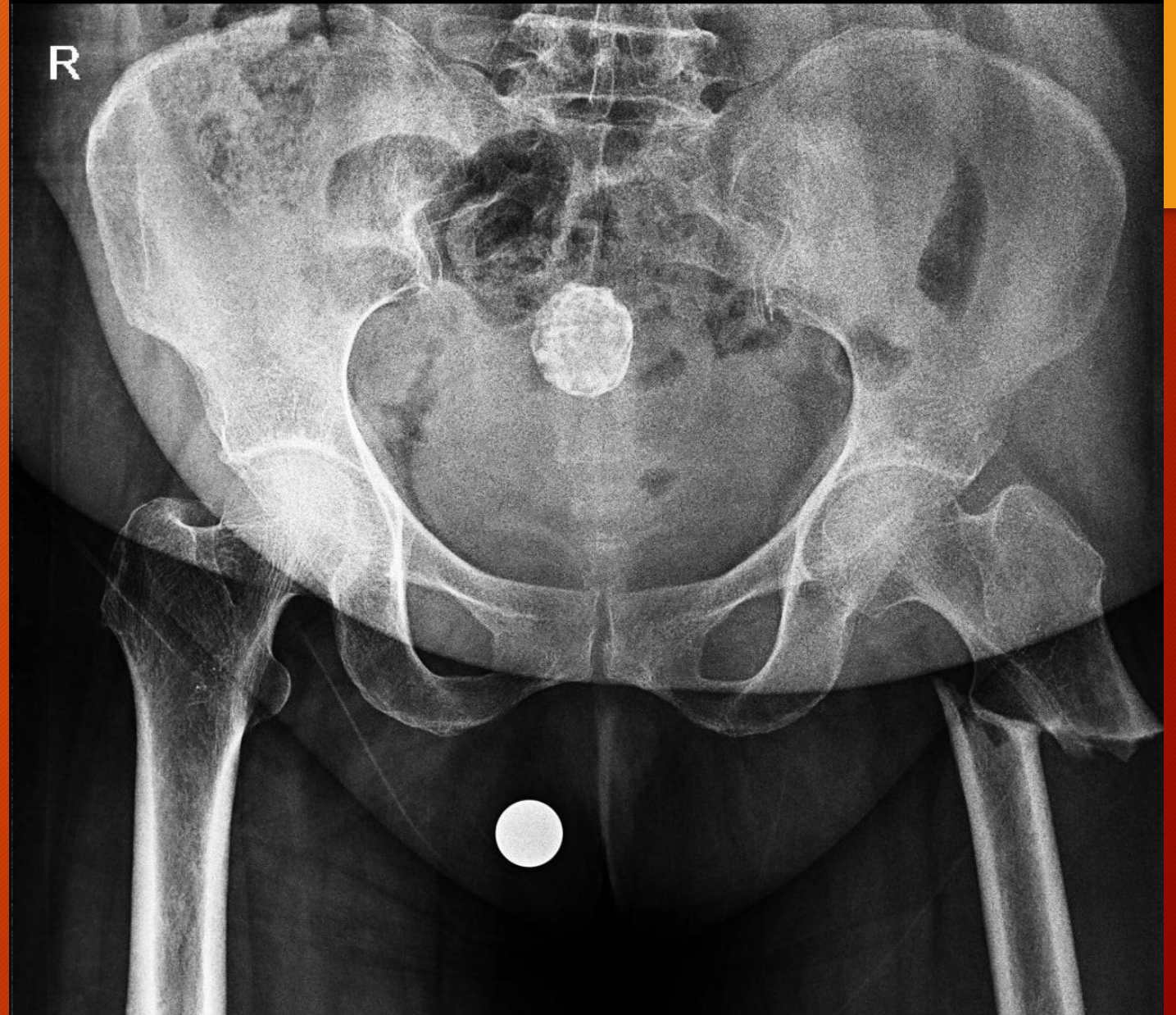

4 months follow up

بیمارستان فوق تخصصی شریعتی تهران

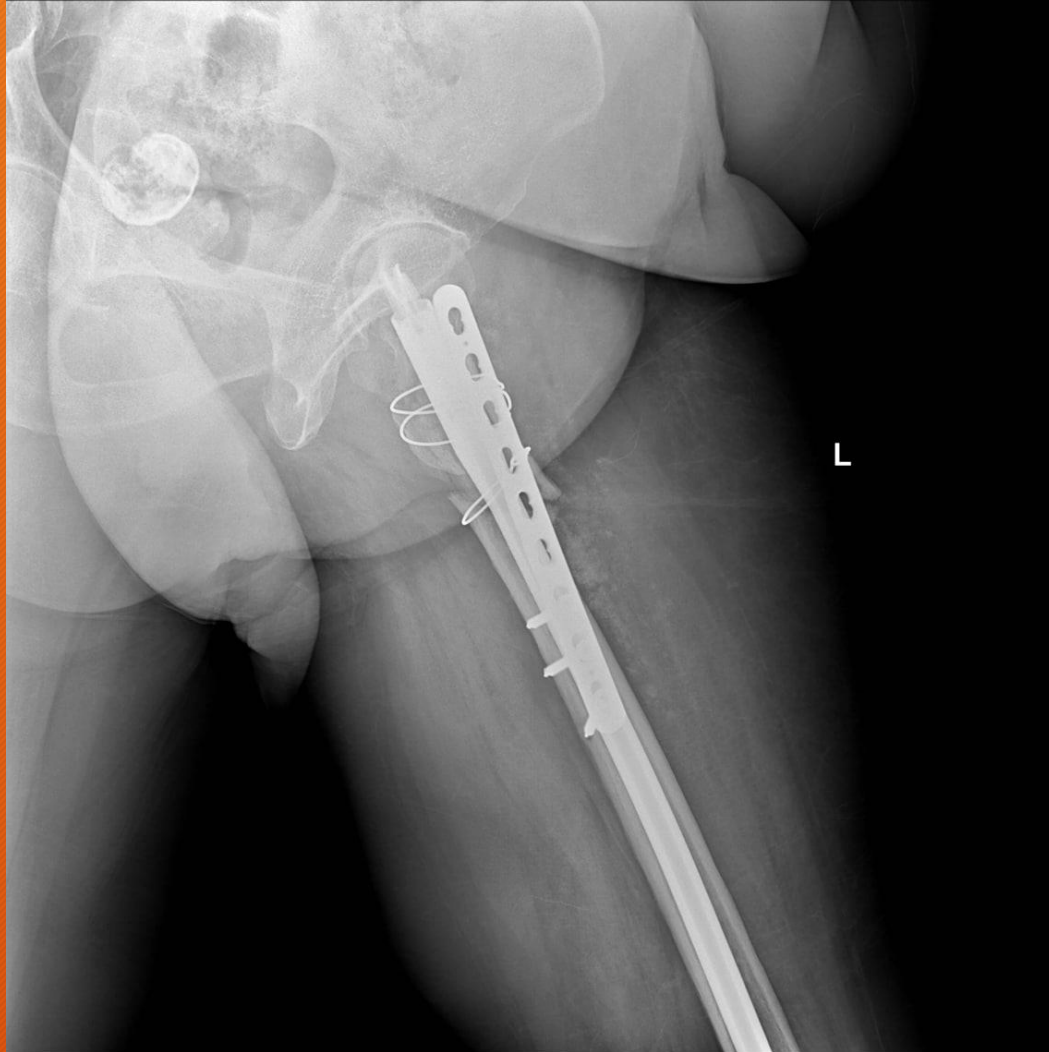

بیمارستان فوق تخصصی شریعتی تهران









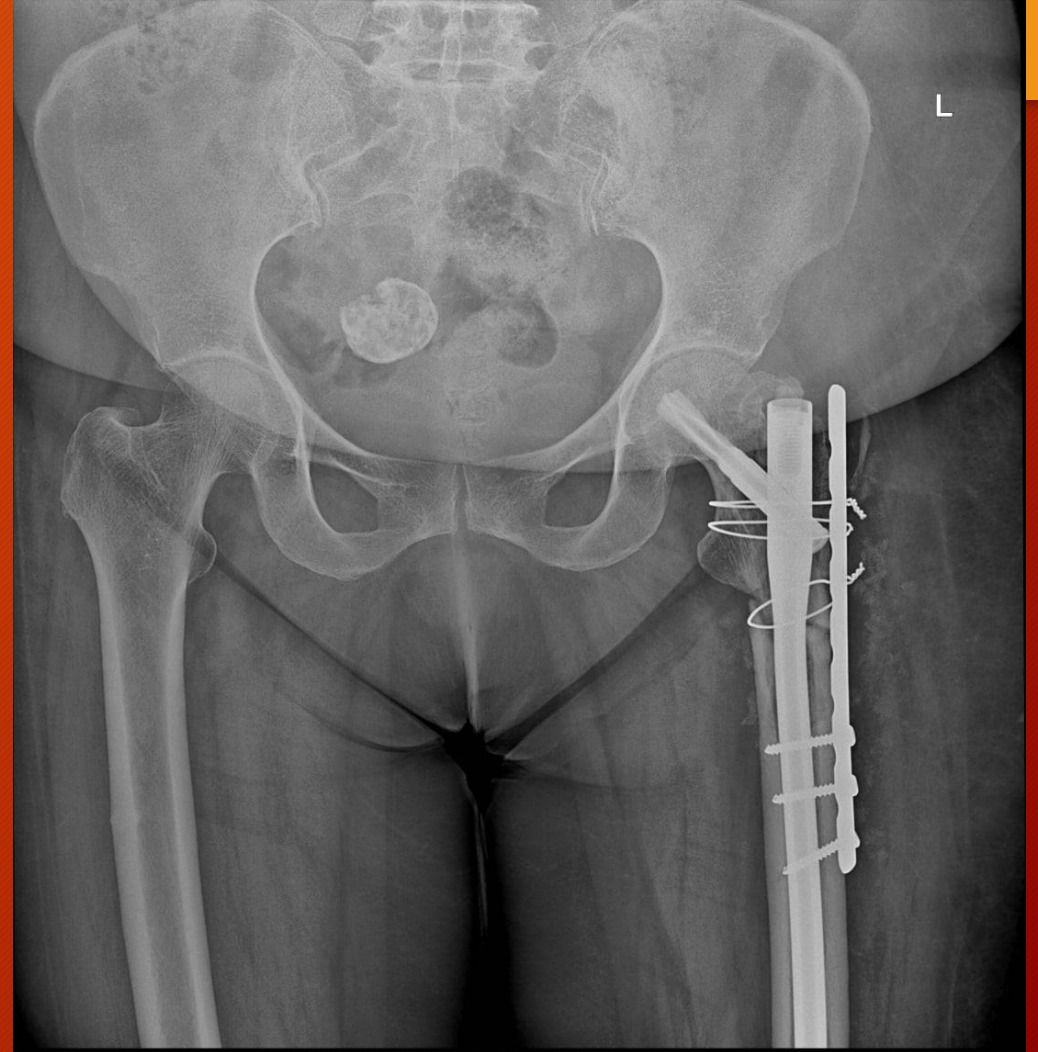

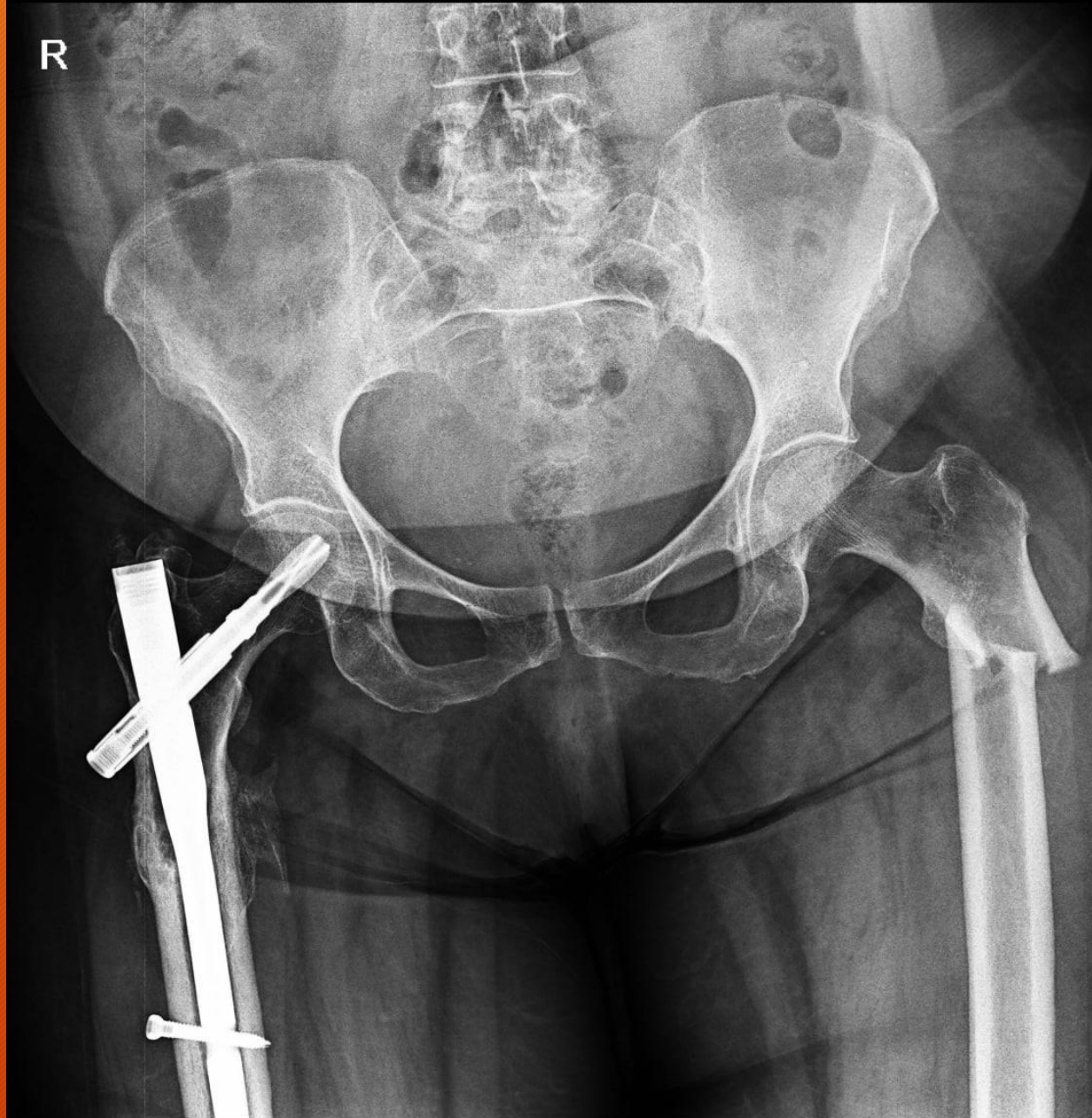

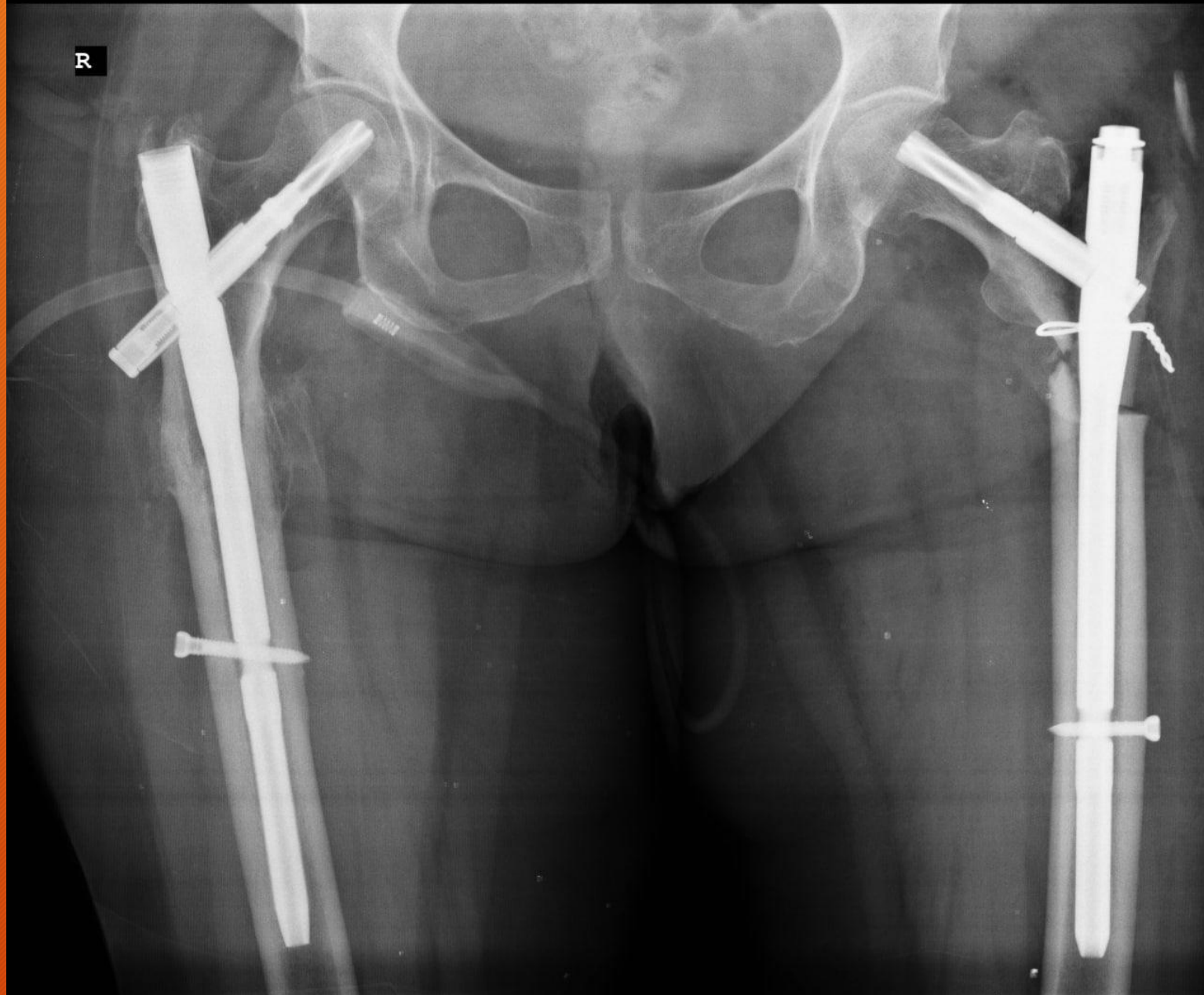

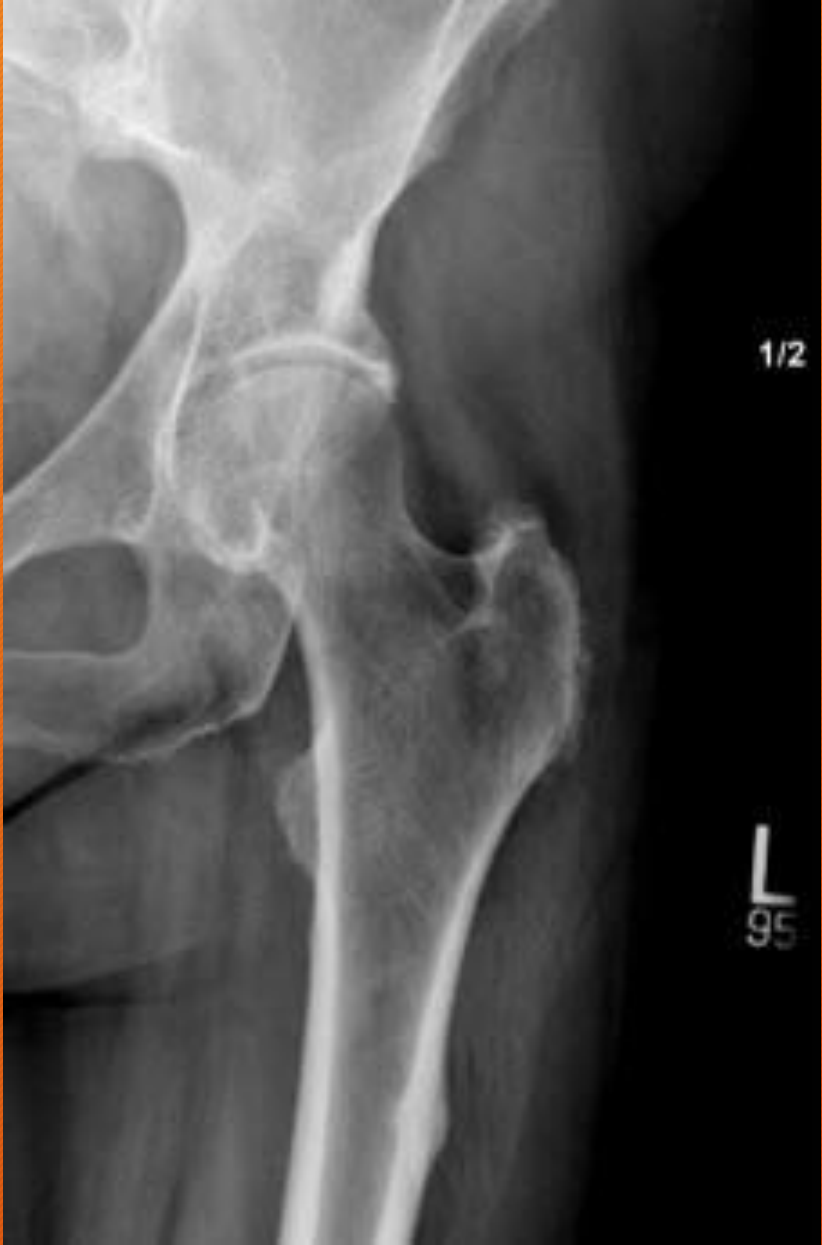

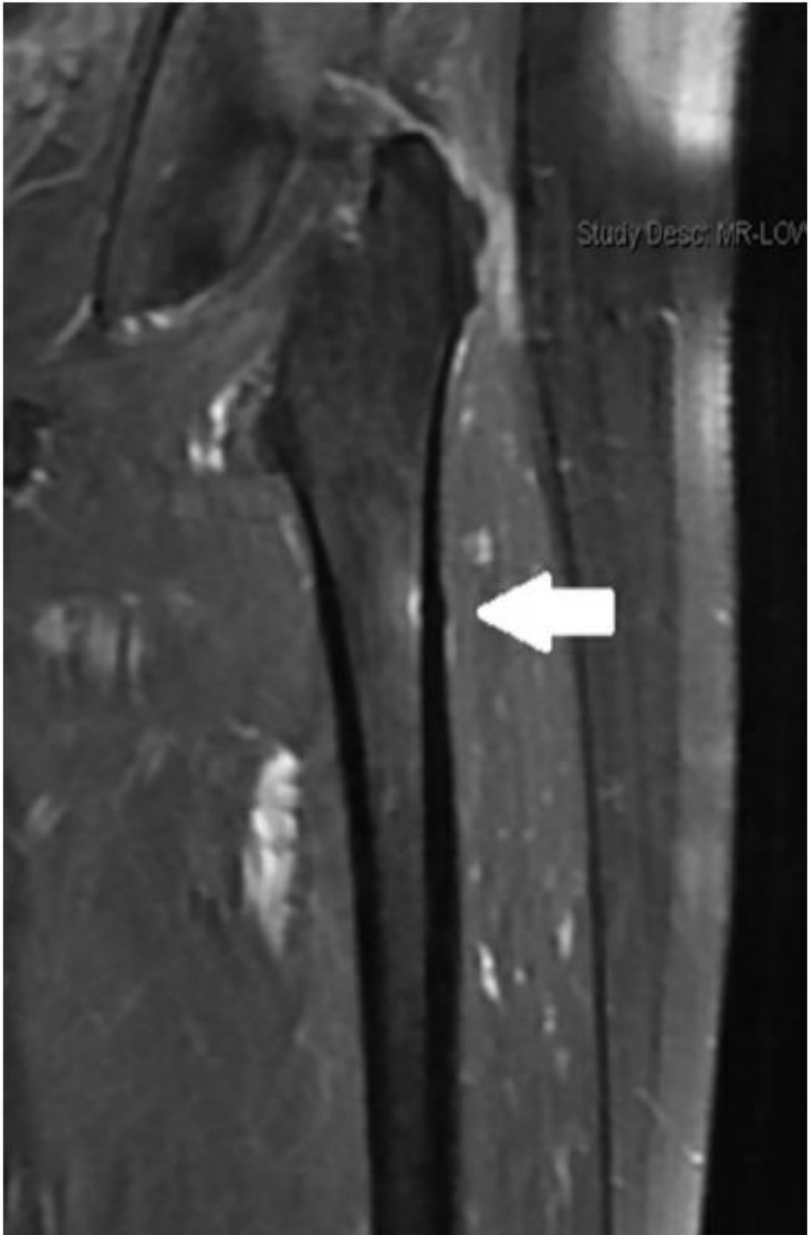

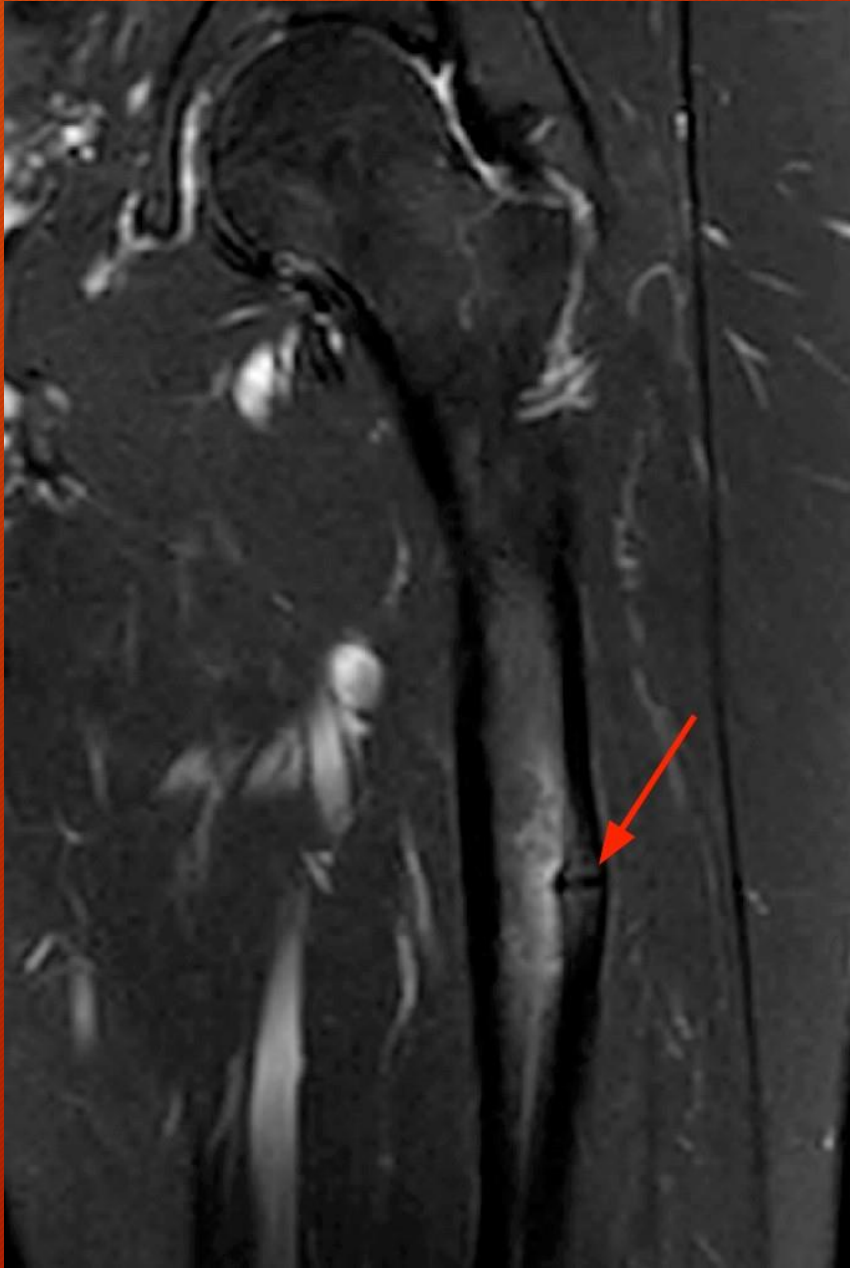

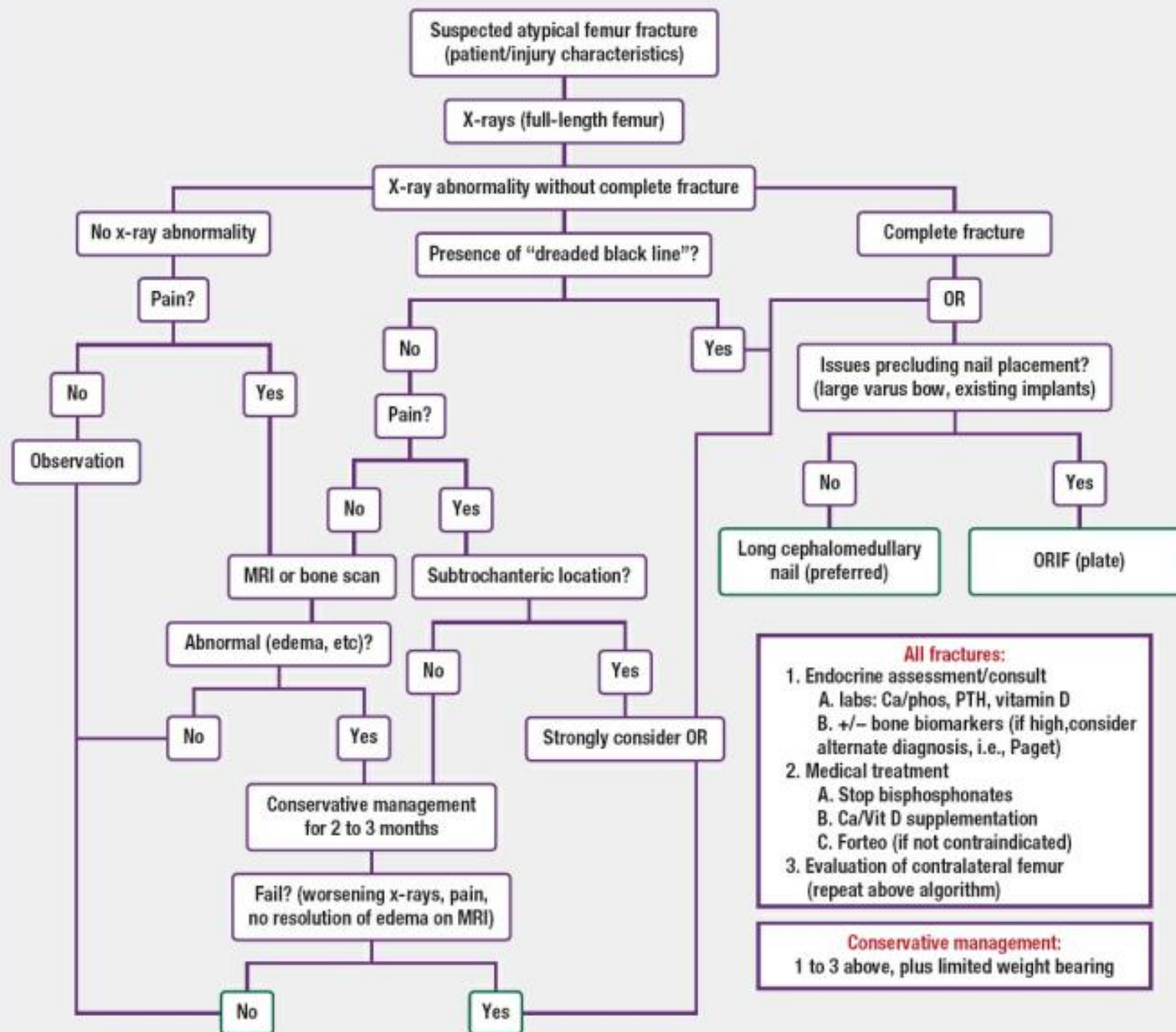

Algorithm 56-1 Author's preferred treatment for atypical femur fractures.



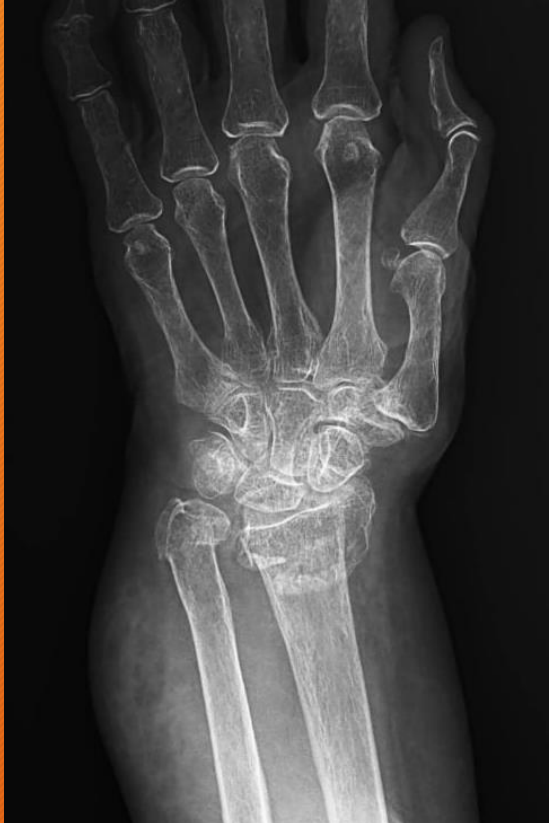

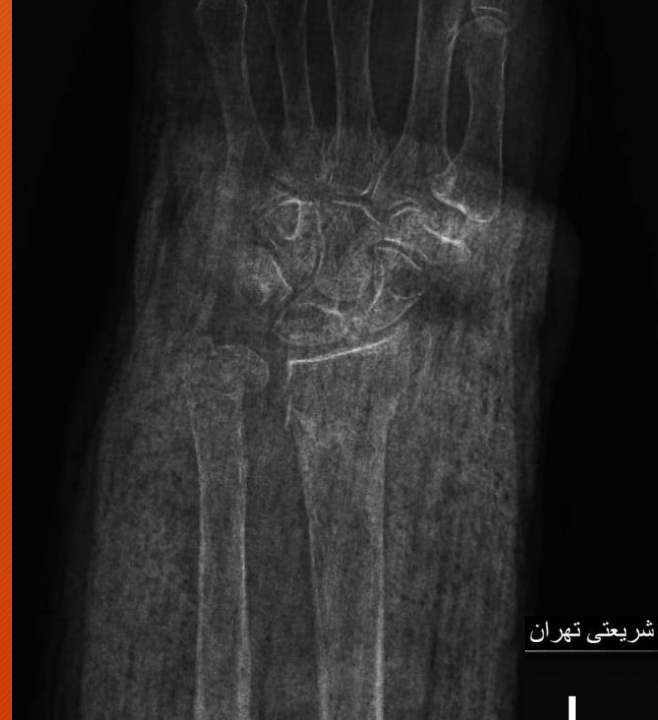

بیمارستان فوق تخصصی شریعتی تهران

L



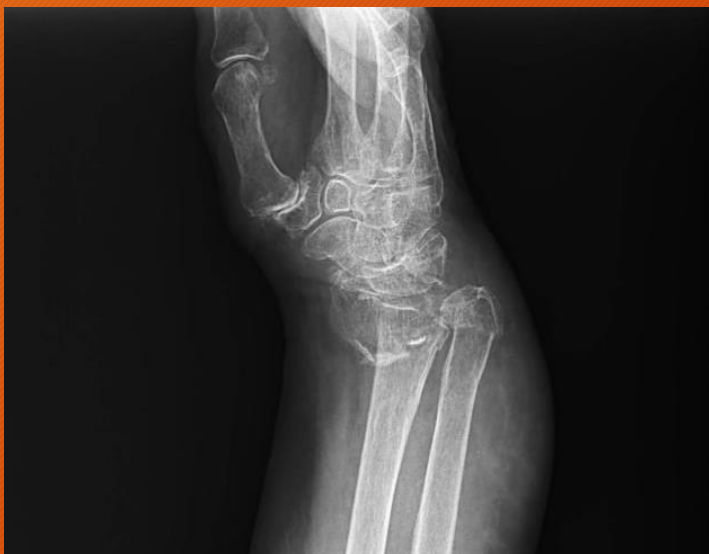

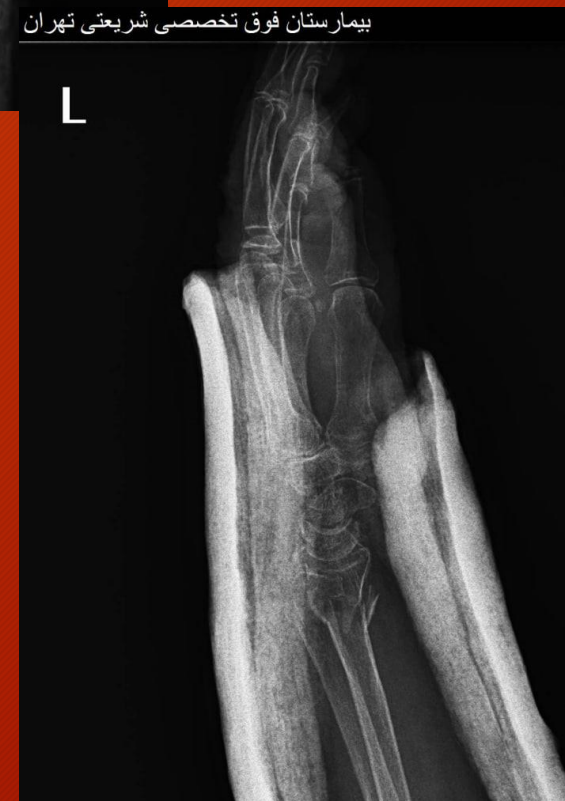

Proximal Humerus fx

بیمارستان فوق تخصصی شریعتی تهران

R



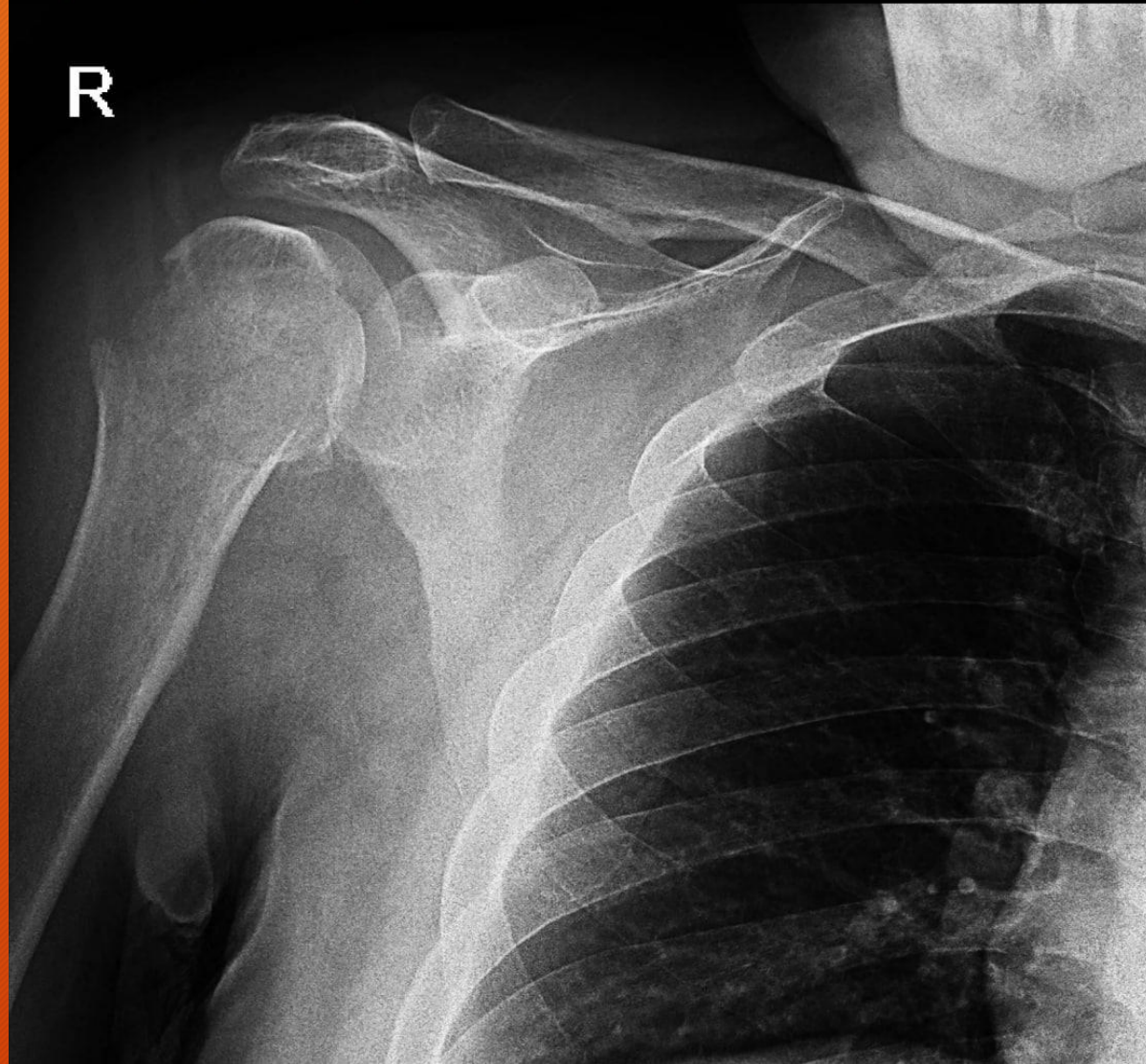

Thank you for your
attention!

